



ISSN: 0975-833X

International Journal of Current Research Vol. 13, Issue, 05, pp.17668-17672, May, 2021

DOI: https://doi.org/10.24941/ijcr.39778.05.2021

### RESEARCH ARTICLE

**OPEN ACCESS** 

# LCH OF THE SCAPULA IN A 2-YEAR-OLD MASQUERADING AS AN ABC: A CASE REPORT AND LITERATURE REVIEW

<sup>1</sup>Aleksandar Popovic, <sup>2</sup>Rana Naous and <sup>3,\*</sup>Timothy A. Damron

<sup>1</sup> Upstate Medical University College of Medicine <sup>2</sup> Upstate Medical University Department of Pathology <sup>3</sup>Upstate Medical University Department of Orthopedic Surgery

### ARTICLE INFO

### Article History:

Received 20th February, 2021 Received in revised form 25<sup>th</sup> March, 2021 Accepted 18th April, 2021 Published online 30th May, 2021

### Key Words

Langerhans Cell Histiocytosis, Aneurysmal Bone Cyst, Scapular, Histiocytes, Hemosiderin, Frozen Section, Cerament.

#### **ABSTRACT**

We describe a unique case of Langerhans Cell Histiocytosis (LCH) arising in the scapula of a 2-year old male child masquerading as an aneurysmal bone cyst (ABC) at clinical presentation and onimaging. Coordination of MRI and open biopsy was conducted. MRI revealed an expansile, multiloculated, septated lesion involving the scapular body and spine, consistent with ABC. Frozen section biopsy favored ABC based on the presence of bloody and cystic areas associated with histiocytes, bland fibroblasts, osteoclast-like giant cells, and hemosiderin deposition. However, final pathological analysis revealed blood-filled cystic spaces lined with fibroblasts, multinucleated giant cells and focal collections of S100+ and CD1a+ histiocytes, consistent with LCH. Following biopsy, the entire lesion was ompletely curetted, leaving only a rim of bone around the native scapula. high speed bur was used to further extend the margins around the lesion to ensure it was entirely removed. Conclusion: This case is of interest as scapular involvement is only occasionally noted in LCH cases. Furthermore, solitary bone involvement in our patient's age group is uncommon in LCH without multi-organ involvement. Lastly, there are only two reported cases in the literature of LCH masquerading as an ABC, with this being the third. Careful pathologic examination and immunohistochemical was crucial in establishing this diagnosis due to the presence of a solitary lesion with fluid-fluid levels.

Copyright © 2021. Aleksandar Popovic et al. This is an open access article distributed under the Creative Commons Attribution License, which permits unrestricted use, distribution, and reproduction in any medium, provided the original work is properly cited.

Citation: Aleksandar Popovic, Rana Naous and Timothy A. Damron. "LCH of the Scapula in a 2-Year-Old Masquerading as an ABC: A Case Report and Literature Review.", 2021. International Journal of Current Research, 13, (05), 17668-17672.

# INTRODUCTION

We describe a rare case of Langerhans Cell Histiocytosis (LCH) of the scapula in a 2-year-old male child who presented with a diffusely enlarged left scapula that was warm to touch with severe pain on movement. LCH is an extremely rare histiocytic disorder with an incidence of 2 per million in children, affecting males to females in a 2:1 ratio.(1,2) Our patient's lesion was initially believed to be an aneurysmal bone cyst (ABC) based on clinical presentation and imaging appearance. ABCs are expansile, non-malignant bone lesions that predominantly affect pediatric populations. They frequently present with localized pain and swelling and upon plain radiography, they will typically appear as lytic expansile solitary lesions of the metaphysic (3).

\*Corresponding author: Timothy A. Damron,

<sup>3</sup>Upstate Medical University Department of Orthopedic Surgery.

The average age of presentation is 10.2 years old and the most commonly affected sites are the femur, tibia, spine, humerus, and pelvis.(4)Our patient's lesion was determined to be LCH with extensive hemorrhage and focal secondary ABC changes following pathological analysis(5,6)Comprehensive work-up showed no other bone or organ involvement. There are only two reported cases in the literature of LCH masquerading as an ABC, with this being the third. Additionally, solitary bone involvement at this age and of the scapula is highly atypical in LCH. Hence, our patient is unique due to his lesion's imaging features, clinical presentation, and location.

Case Presentation: A 2-year-old male child with no significant medical history presented to the pediatrician with 1month of left shoulder pain, forward positioning of the shoulder, and a protuberant scapula. There was no history of trauma, congenital defects, or other symptoms. Initial radiographs revealed a lytic, expansile, radiolucent scapular body bone lesion (Fig. 1).

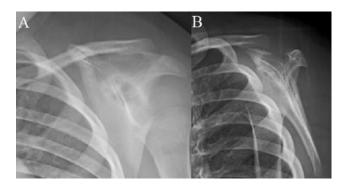

Figure 1. Initial radiographs. Radiolucent lesion with motheaten borders is seen (arrowheads) on AP (A) and scapular spine (B) views

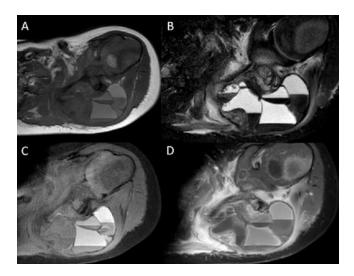

Figure 2. BaselineMRI of the shoulder.Expansile lesion involving the body of the left scapula is seen. 2A: Axial T1 (TR 580, TE 9). 2B: Axial STIR (TR4964, TE 60). 2C: Axial Pre- (TR 698, TE 9). 2D: Axial post-Gadolinium- (TR 698, TE 9). Multiple fluid/fluid levels within the lesion, perilesional edema on the fluid sensitive sequences, and diffuse lesional enhancement all suggested ABC with possible pathologic fracture

After orthopedic oncology consultation, coordination of MRI and open biopsy under a single episode of general anesthesia (GA) was planned.(7) MRI with and without Gadolinium revealed the presence of an expansile, multi-loculated, septated lesion involving the scapular body and spine (Fig. 2). Multiple fluid-fluid levels were noted within the reflectingintralesional blood products. No solid component was apparent on any MRI images. Perilesional intraosseous edema in the surrounding scapula and adjacent periscapular muscles was noted, suggesting either occult pathologic fracture, or secondary ABC associated with primary chondroblastoma, LCH, osteoid osteoma/osteoblastoma, or infection(8). Immediately following MRI the patient was transported to the OR where an open biopsy was planned. Under general anesthesia, fluoroscopy was used to localize the bone lesion and plan the incision. A 3cm incision was made longitudinally over the body of the scapula extending cephalad to the scapular spine and dissection carried down to bone. A scalpel blade was utilized to enter the almost non-existent outer cortex. A 1 cm diameter window was created for the biopsy. Tissue obtained consisted of multiple fragments of redbrown tissue. Frozen section favored ABC based on the presence of bloody and cystic areas associated with histiocytes, bland fibroblasts, osteoclast-like giant cells, and hemosiderin deposition (Fig. 3A-B).

The incision was then extended and the entire lesion was then completely curetted, leaving only a rim of bone around the native scapula.

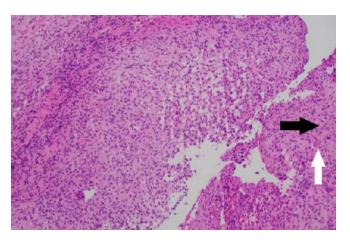

Figure 3. Frozen section pathology. Low power magnification shows moderately cellular tissue with admixed osteoclast-like giant cells (white arrow) and hemosiderin (black arrow)originally interpreted as ABC

A high speed bur was used to further extend the margins around the lesion to ensure it was entirely removed. During intralesional curettage, the gross appearance was again felt to be consistent with ABC given the findings of blood-filled pools separated by septations. The resulting defect was filled with synthetic bone filler (Cerament, Bone Support, Inc)and defect filling was confirmed fluoroscopically.

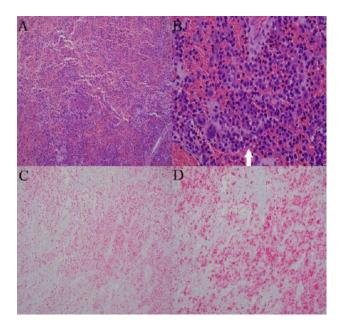

Figure 4. Final pathology. Low-power magnification shows loose histiocytic aggregates admixed with inflammation and hemorrhage (A). High-power image shows characteristic Langerhans cells (white arrow) with nuclear grooving and eosinophilic cytoplasm admixed with osteoclast-like multinucleated giant cells, and eosinophils (B). Langerhans cells show nuclear and cytoplasmic positivity for S100 (C) and characteristic membranous immunoreactivity for CD1a (D)

Final pathological analysis showed loose aggregates of histiocytes with nuclear grooving and eosinophilic cytoplasm admixed with osteoclast-like multinucleated giant cells, eosinophils, lymphocytes and hemosiderin-laden macrophages set in an extensively bloody background (Fig. 4A-4B).

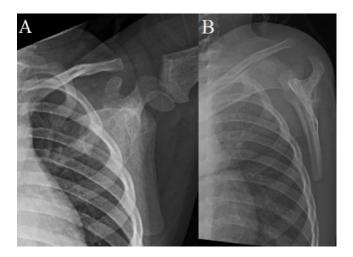

Figure 5. Follow-up x-ray: The previously visualized lucency in the left scapula now shows radiodense material representing incorporating synthetic filler

Table I. Bone Lesions with Fluid-Fluid Levels on MRI

### Aneruysmal Bone Cyst (ABC)

Primary ABC

Secondary ABC

Giant cell tumors

Chondroblastoma

Osteoblastoma

Simple Bone Cyst (after fracture)

Telangiectactic Osteosarcoma

Uncommon Causes

Metastases (esp. Renal Cell and Lung primaries)

Synovial sarcoma

Synovial hemangioma

Myositis ossificans

Adamantinoma

Neurogenic tumors

Gaillard F. Fluid-fluid containing bone lesions.

 $https://radiopaedia.org/\ articles/fluid-fluid-level-containing-bone-lesions-2? lang=us$ 

Table 2. Mnemonic for Bone Lesions with Fluid-Fluid Levels on MRI

G	Giant cell tumors
О	Osteoblastoma
A	Aneurysmal bone cyst
T	Telangiectactic osteosarcoma
S	Sarcomas (esp. synovial)
C	Chondroblastoma
S	Simple bone cyst and synovial hemangioma
F	Fibroxanthoma (non-ossifying fibroma)

Bell DJ, Chen T. Fluid-fluid level containing bone lesions (mnemonic). https://radiopaedia.org/articles/fluid-fluid-level-containing-bone-lesions-mnemonic?lang=us

cystic spaces lined with fibroblasts, multinucleated giant cells and focal collections of histiocytes with nuclear grooving were also focally identified. Histiocytes were positive for CD1a and S100 by immunohistochemistry, consistent with Langerhans cells (Fig. 4C-4D).(9,10)Given those findings, the lesion was diagnosed as LCH with extensive hemorrhage and focal secondary ABC changes rather than primary ABC. Subsequent evaluation by Pediatric Oncology included staging with skeletal survey and laboratory work. All imaging and laboratory analysis suggested no additional LCH. Observation was elected going forward. At three months post-operation, the patient had no pain, was participating unrestricted in all activities, and had regained full active range of shoulder motion without local tenderness or masses. Three-month scapular radiographs showed graft material incorporation without any recurrence (Fig.5).

## **DISCUSSION**

The differential diagnoses (DDX) for this patient shifted based upon each piece of clinical, imaging, and pathologic evidence obtained. Due to the patient's age and progressively enlarging, painful intraosseous bone lesion, metastatic neuroblastoma, osteomyelitis, and LCH were considered in the initial DDX.(5,11-15)Inclusion of neuroblastoma metastatic to bone in our initial clinical-imaging differential diagnosis was due to the young age of the patient with painful aggressive bone involvement. Langerhans cell histiocytosis was considered initially due to the patient's young age, although the scapula is the least common skeletal site (16,17). The MRI findingsshifted the differential to primary ABC, secondary ABC, or telangiectatic osteosarcoma (18-20). Imaging findings were inconsistent with metastatic neuroblastoma. In LCH, MRI often shows well-defined lesions with a high T2 and low T1-weighted appearance but only rarely fluid-fluid levels.(17) In this case, the radiographic appearance was atypical of LCH particularly on MRI. Presence of perilesional edema on MRI, however, suggested the possibility of an associated pathologic fracture, as well as secondary ABC associated with chondroblastoma, LCH, osteoma/osteoblastomaor infection. Intra-operative frozen section suggested primary ABC, as nomalignant or primary component was identified and characteristic features of LCH were not recognized. Only upon further review of the histology was LCH confirmed. The most distinctive radiographic findings in this case werefluid-fluid levels and septations. The most common causes for bone lesions with fluid-fluid levels are shown in Table I along with rare causes. A suggested mnemonic for these lesions (GOATS CSF) as shown in Table II. LCH is not included in either the suggested differential diagnosis or the mnemonic due to its extreme rarity.

Based on MRI, our patient was felt to most likely have an ABC, a benign bone lesion most commonly affecting children and presenting with localized pain, swelling, and even pathologic fracture.(21,22)Plain radiography typically reveals expansile radiolucencies circumscribed by a thin layer of periosteal bone as evident in this case.On MRI, numerous blood-filled channels with fluid-fluid levels divided by septations are seen.(4,23)Both plain film and MRI findings in our patient suggested ABC, with the differential diagnosis including secondary ABC and telangiectatic osteosarcoma (24-26) Histopathology of ABC shows cavernous blood-filled spaces without endothelial lining, benign giant cells, spindle cells, and thin strands of woven bone (27). Only final histology review provided a firm diagnosis of LCH. Thechange in diagnosis was based upon morphologic identification of the characteristic Langerhans cells confirmed byexpression of CD1a and S100. In retrospect, the tissue fragments on the frozen section slides with the loose Langerhans cell histiocytic clusters admixed with osteoclast-like giant cells and hemosiderin deposition were originally misinterpreted at the time of the frozen section evaluation as being fibrous septae with bland fibroblasts and osteoclast-like giant cells similar to those seen in ABC. Both frozen section artifacts and unusual presence of intra-tumoral blood-filled cystic spaces played a significant role in misinterpretation at the time of the frozen section evaluation. The presence of blood lakes within the tumor ultimately explained the fluid-fluid levels and septations noted on MRI.

The pathological cells of LCH are the Langerhans cells, which are characterized by their ovoid or shape, unobtrusive nucleoli, lobulated nuclei, and eosinophilic cytoplasm (13). The background stroma in LCH demonstrates eosinophils, neutrophils and monocyte-derived histiocytes. Langerhans cells of LCH lack dendritic cell processes, unlike normal skin Langerhans cells.(13) However, similar to skin Langerhans cells, the pathologic cells of LCH express the markers CD1a, S100, and CD207 (langerin). Diagnosis of LCH is ultimately based on pathologyresults, with fine needle aspiration or core biopsy usually sufficient to yield the required material for diagnosis.(28,29)However, identity of the Langerhans cells must be confirmed via positive immunostaining for CD1a, (langerin) or electron microscopy S100 or CD207 identification of Birbeck granules.(30-32). Furthermore, over 50% of patients with LCH carryan oncogenic BRAF V600E mutation.(33,34) Our patient was not evaluated for BRAF mutation. The V600E mutation is not specific for LCH, also being found in melanoma, hairy cell leukemia, and Erdheim-Chester disease (another disorder of histiocytes). (33,35–37). Following diagnosis, imaging is required to stage the extent of involvement.

A skeletal survey, skull films, and chest radiograph are often sufficient.(18) However, depending on suspected systemic involvement, CT, PET, and/or MRI may also be useful.(38-40)In our case, pediatric oncology did not recommend additional staging evaluation due to lack of signs indicative of recurrent disease or multisystem disease. For isolated skeletal involvement, no additional treatment beyond surgery is necessary, although careful observation is prudent to ensure that additional lesions do not arise, particularly in young patients such as our case.(7,41)While there is no universally accepted treatment protocol for LCH apart from cranial locations, minimally invasive and localized approaches are typically preferred.(28) Solitary bone lesions have a good prognosis with curettage with low rates of recurrence, particularly among pediatric patients.(42,43) In patients with multifocal bone involvement, corticosteroids and vinblastine are typically used with good results and they are well tolerated.(7)Our patient was treated in Stratum VI (Natural History and Management) protocol in the LCH-IV Interenational Collaborative Treatment Protocol for Children and Adolescents with Langerhans Cell Histiocytosis (www.cancer.gov > clinical trials > NCT02205762).(44)

Other reports of similar presentations are rare. Only two cases have been reported. One 8-year-old girl was discovered to have an occipital bump. MRI showed an expansile, destructive and lytic mass located with multiple fluid-filled levels favoring an ABC as in our case. However, upon excision and biopsy, the characteristic features of LCH were found.(45) The second report involved a 2-year-old male patient with ABC secondary to LCH, also on the occiput.(46)Thus, the current report is the first documented instance of LCH masquerading as an ABC outside of the skull. In conclusion, we present an unusual case of LCH with extensive hemorrhage mimicking primary ABCon imaging modalities. Hemorrhagic LCH is an entity that should be considered in the differential diagnosis of bone lesions with fluid-fluid levels. Pathologic examination and a thorough immunohistochemical work up play a vital role in establishing this rare and challenging diagnosis.

**Conflict of interest:** The authors confirm that we have no conflicts of interest to report

### **Abbreviations**

LCH	Langerhans cell histiocytosis
ABC	Aneurysmal bone cyst
GA	General anesthesia
DDX	Differential diagnosis

# REFERENCES

- 1. Guyot-Goubin A, Donadieu J, Barkaoui M, Bellec S, Thomas C, Clavel J. 2008. Descriptive epidemiology of childhood Langerhans cell histiocytosis in France, 2000-2004. *Pediatr Blood Cancer*. Jul;51(1):71–5.
- 2. Malpas JS. 1998. Langerhans cell histiocytosis in adults. *Hematol Oncol Clin North Am.*, Apr;12(2):259–68.
- 3. Dios AMVD, Bond JR, Shives TC, McLeod RA, Unni KK. 1992. Aneurysmal bone cyst. A clinicopathologic study of 238 cases. *Cancer.*, 69(12):2921–31.
- 4. Cottalorda J, Kohler R, Sales de Gauzy J, Chotel F, Mazda K, Lefort G. et al., 2004. Epidemiology of aneurysmal bone cyst in children: a multicenter study and literature review. J Pediatr Orthop B. Nov;13(6):389–394.
- Mankin HJ, Hornicek FJ, Ortiz-Cruz E, Villafuerte J, Gebhardt MC. 2005. Aneurysmal bone cyst: a review of 150 patients. *J Clin Oncol Off J Am Soc Clin Oncol.*, Sep 20;23(27):6756–62.
- 6. Kransdorf MJ, Sweet DE. 1995. Aneurysmal bone cyst: Concept, controversy, clinical presentation, and imaging. *Am J Roentgenol.*, 164(3):573–80.
- 7. Haupt R, Minkov M, Astigarraga I, Schäfer E, Nanduri V, Jubran R. et al., 2013. Langerhans cell histiocytosis (LCH): Guidelines for diagnosis, clinical work-up, and treatment for patients till the age of 18 years. *Pediatr Blood Cancer.*, 60(2):175–84.
- 8. Yildiz C, Erler K, Atesalp AS, Basbozkurt M. Benign bone tumors in children. Curr Opin Pediatr. 2003 Feb;15(1):58–67.
- Dziegiel P, Dolil ska-Krajewska B, Duma ska M, Wecławek J, Jele M, Podhorska-Okołów M. et al., 2007. Coexpression of CD1a, langerin and Birbeck's granules in Langerhans cell histiocytoses (LCH) in children: ultrastructural and immunocytochemical studies. *Folia Histochem Cytobiol.*, 45(1):21–5.
- 10. Allen CE, Li L, Peters TL, Leung H-CE, Yu A, Man T-K, et al., 2010. Cell-specific gene expression in Langerhans cell histiocytosis lesions reveals a distinct profile compared with epidermal Langerhans cells. *J Immunol Baltim Md.*, 1950. Apr 15;184(8):4557–67.
- 11. Peltola H, Pääkkönen M. 2014. Acute Osteomyelitis in Children. *N Engl J Med.*, Jan 23;370(4):352–60.
- 12. Newman B, Hu W, Nigro K, Gilliam AC. 2007. Aggressive histiocytic disorders that can involve the skin. *J Am Acad Dermatol*. Feb;56(2):302–16.
- Nakamine H, Yamakawa M, Yoshino T, Fukumoto T, Enomoto Y, Matsumura I. 2016. Langerhans Cell Histiocytosis and Langerhans Cell Sarcoma: Current Understanding and Differential Diagnosis. J Clin Exp Hematop JCEH. Dec 13;56(2):109–18.
- Lonergan GJ, Schwab CM, Suarez ES, Carlson CL. 2002.
  Neuroblastoma, ganglioneuroblastoma, and ganglioneuroma: radiologic-pathologic correlation.
  Radiogr Rev Publ Radiol Soc N Am Inc. Aug;22(4):911–34.

- 15. Lin PP, Thenappan A, Deavers MT, Lewis VO, Yasko AW. 2005. Treatment and prognosis of chondroblastoma. *Clin Orthop.*, 438:103–9.
- 16. Tsirakis G, Kaparou M, Kanellou P, Kontakis G, Alexandrakis MG. 2012. Langerhans cell histiocytosis in the right scapula in ayoung man. In.
- 17. Song YS, Lee IS, Yi JH, Cho KH, Kim DK, Song JW. 2011. Radiologic findings of adult pelvis and appendicular skeletal Langerhans cell histiocytosis in nine patients. *Skeletal Radiol*. Nov;40(11):1421–6.
- 18. Meyer JS, De Camargo B. 1998. The role of radiology in the diagnosis and follow-up of Langerhans cell histiocytosis. *Hematol Oncol Clin North Am*. Apr;12(2):307–26.
- 19. Hiorns M, Owens C. Radiology of neuroblastoma in children. Eur Radiol. 2001 Oct 1;11(10):2071–81.
- Cochrane L-A, Prince M, Clarke K. Langerhans' cell histiocytosis in the paediatric population: presentation and treatment of head and neck manifestations. J Otolaryngol. 2003 Feb;32(1):33–7.
- Copley L, Dormans JP. Benign pediatric bone tumors. Evaluation and treatment. Pediatr Clin North Am. 1996 Aug;43(4):949–66.
- Park HY, Yang SK, Sheppard WL, Hegde V, Zoller SD, Nelson SD, et al. Current management of aneurysmal bone cysts. Curr Rev Musculoskelet Med. 2016 Oct 24;9(4):435–44.
- 23. Creager AJ, Madden CR, Bergman S, Geisinger KR. Aneurysmal Bone CystFine-Needle Aspiration Findings in 23 Patients With Clinical and Radiologic Correlation. Am J Clin Pathol. 2007 Nov 1;128(5):740–5.
- 24. Murphey MD, wan Jaovisidha S, Temple HT, Gannon FH, Jelinek JS, Malawer MM. Telangiectatic Osteosarcoma: Radiologic-Pathologic Comparison. Radiology. 2003 Nov 1;229(2):545–53.
- 25. Liu J, Liu S, Wang J, Zhu W, Hua Y, Sun W, et al. Telangiectatic osteosarcoma: a review of literature. OncoTargets Ther. 2013 May 28;6:593–602.
- 26. Discepola F, Powell TI, Nahal A. Telangiectatic Osteosarcoma: Radiologic and Pathologic Findings. RadioGraphics. 2009 Mar 1;29(2):380–3.
- Rapp TB, Ward JP, Alaia MJ. Aneurysmal Bone Cyst. JAAOS - J Am Acad Orthop Surg. 2012 Apr;20(4):233–241.
- 28. Yasko AW, Fanning CV, Ayala AG, Carrasco CH, Murray JA. Percutaneous techniques for the diagnosis and treatment of localized Langerhans-cell histiocytosis (eosinophilic granuloma of bone). J Bone Joint Surg Am. 1998 Feb;80(2):219–28.
- Kumar P, Singh A, Gamanagatti S, Kumar S, Chandrashekhara SH. Imaging findings in Erdheim-Chester disease: what every radiologist needs to know. Pol J Radiol. 2018;83:e54–62.
- 30. Wilson AJ, Maddox PH, Jenkins D. CD1a and S100 antigen expression in skin Langerhans cells in patients with breast cancer. J Pathol. 1991 Jan;163(1):25–30.
- 31. Valladeau J, Ravel O, Dezutter-Dambuyant C, Moore K, Kleijmeer M, Liu Y, et al. Langerin, a novel C-type lectin specific to Langerhans cells, is an endocytic receptor that induces the formation of Birbeck granules. Immunity. 2000 Jan;12(1):71–81.
- 32. Titgemeyer C, Grois N, Minkov M, Flucher-Wolfram B, Gatterer-Menz I, Gadner H. Pattern and course of single-system disease in Langerhans cell histiocytosis data from

- the DAL-HX 83- and 90-study. Med Pediatr Oncol. 2001 Aug;37(2):108–14.
- 33. Badalian-Very G, Vergilio J-A, Degar BA, MacConaill LE, Brandner B, Calicchio ML, et al. Recurrent BRAF mutations in Langerhans cell histiocytosis. Blood. 2010 Sep 16;116(11):1919–23.
- 34. Berres M-L, Lim KPH, Peters T, Price J, Takizawa H, Salmon H, et al. BRAF-V600E expression in precursor versus differentiated dendritic cells defines clinically distinct LCH risk groups. J Exp Med. 2014 Apr 7;211(4):669–83.
- 35. Davies H, Bignell GR, Cox C, Stephens P, Edkins S, Clegg S, et al. Mutations of the BRAF gene in human cancer. Nature. 2002 Jun 27;417(6892):949–54.
- 36. Long GV, Menzies AM, Nagrial AM, Haydu LE, Hamilton AL, Mann GJ, et al. Prognostic and clinicopathologic associations of oncogenic BRAF in metastatic melanoma. J Clin Oncol Off J Am Soc Clin Oncol. 2011 Apr 1;29(10):1239–46.
- 37. Emile J-F, Abla O, Fraitag S, Horne A, Haroche J, Donadieu J, et al. Revised classification of histiocytoses and neoplasms of the macrophage-dendritic cell lineages. Blood. 2016 Jun 2;127(22):2672–81.
- 38. Zaveri J, La Q, Yarmish G, Neuman J. More than Just Langerhans Cell Histiocytosis: A Radiologic Review of Histiocytic Disorders. RadioGraphics. 2014 Nov 1;34(7):2008–24.
- 39. Chaudhary V, Bano S, Aggarwal R, Narula MK, Anand R, Solanki RS, et al. Neuroimaging of Langerhans cell histiocytosis: a radiological review. Jpn J Radiol. 2013 Dec 1;31(12):786–96.
- 40. Schmidt S, Eich G, Geoffray A, Hanquinet S, Waibel P, Wolf R, et al. Extraosseous Langerhans Cell Histiocytosis in Children. RadioGraphics. 2008 May 1;28(3):707–26.
- 41. Héritier S, Jehanne M, Leverger G, Emile J-F, Alvarez J-C, Haroche J, et al. Vemurafenib Use in an Infant for High-Risk Langerhans Cell Histiocytosis. JAMA Oncol. 2015 Sep 1;1(6):836–8.
- 42. Ghanem I, Tolo VT, D'Ambra P, Malogalowkin MH. Langerhans cell histiocytosis of bone in children and adolescents. J Pediatr Orthop. 2003 Feb;23(1):124–30.
- 43. Karagoz Guzey F, Bas NS, Emel E, Alatas I, Kebudi R. Polyostotic monosystemic calvarial and spinal langerhans' cell histiocytosis treated by surgery and chemotherapy. Pediatr Neurosurg. 2003 Apr;38(4):206–11.
- 44. North American Consortium for Histiocytosis. LCH-IV, International Collaborative Treatment Protocol for Children and Adolescents With Langerhans Cell Histiocytosis - Full Text View - ClinicalTrials.gov [Internet]. [cited 2020 Sep 2]. Available from: https://clinicaltrials.gov/ct2/ show/NCT02205762
- 45. Krishnan C. Langerhans Cell Histiocytosis Masquerading As Aneurysmal Bone Cyst. *J Clin Oncol*. 2011 Jun 27;29(24):e688–90.
- Roncaroli F, Consales A, Galassi E, Bernardi B, Valeri B.
  2001. Occipital Aneurysmal Bone Cyst Secondary to *Eosinophilic Granuloma. Pediatr Neurosurg..*, 35(2):103–6.