

Available online at http://www.journalcra.com

International Journal of Current Research Vol. 8, Issue, 06, pp.33603-33605, June, 2016 INTERNATIONAL JOURNAL OF CURRENT RESEARCH

RESEARCH ARTICLE

FREQUENCY OF DENTAL DEVELOPMENTAL ANOMALIES IN CHENNAI POPULATION- A RADIOGRAPHIC STUDY

¹Sruthi Srinivasan and ^{*,2}Abilasha, R.

¹Bachelor of Dental Surgery, Saveetha Dental College & Hospitals, Chennai, Tamilnadu ²Department of Oral and Maxillofacial Pathology, Saveetha Dental College & Hospitals, Chennai, Tamilnadu

ARTICLE INFO	ABSTRACT
Article History: Received 24 th March, 2016 Received in revised form 16 th April, 2016 Accepted 15 th May, 2016	Dental anomalies may result in problems in maxillary and mandibular arch length and occlusion. The possible etiological factor for these anomalies may be the mutation of genes in the prenatal and postnatal period which may result in anomalies in tooth size, shape, position, number, and structure (Basdra <i>et al.</i> , 2000; Baydas <i>et al.</i> , 2005; Garn <i>et al.</i> , 1965; Kotsomitis <i>et al.</i> , 1996; Sofaer, 1979). These anomalies may involve either one tooth or all the teeth or may be present as a part of any
Published online 30 th June, 2016	systemic disorder (Basdra <i>et al.</i> , 2000) Changes in the number of teeth include supernumerary teeth (hyperdontia), i.e. excess teeth or hypodontia (less number of teeth or missing teeth). Anomalies
Key words:	of shape of teeth include microdontia and macrodontia. Anomalies of shape include gemination, fusion, root dilacerations, taurodontism, and concrescence. Gemination is defined as a single
Dental anomaly, Congenitally missing teeth, Developmental, Impacted teeth.	enlarged tooth or joined (double) tooth in which the tooth count is normal when the anomalous tooth is counted as one. Fusion is defined as a single enlarged tooth or joined (double) tooth in which the tooth count reveals a missing tooth when the anomalous tooth is counted as one. Taurodontism is a developmental anomaly of molar teeth in which the body of the affected teeth is very large with short roots and bifurcation near the apex. Dilaceration is any abnormal bend in the root or crown of a tooth. Radiographic and clinical examination will help dentists to diagnose these dental anomalies. The aim of the present study is to determine the presence of various developmental anomalies through examination of panoramic radiographs in

Copyright©2016, Sruthi Srinivasan and Abilasha. This is an open access article distributed under the Creative Commons Attribution License, which permits unrestricted use, distribution, and reproduction in any medium, provided the original work is properly cited.

a limited population.

Citation: Sruthi Srinivasan and Abilasha, R. 2016. "Frequency of dental developmental anomalies in Chennai population- A radiographic study", *International Journal of Current Research*, 8, (06), 33603-33605.

INTRODUCTION

Dental anomalies may result in problems in maxillary and mandibular arch length and occlusion. The possible etiological factor for these anomalies may be the mutation of genes in the prenatal and postnatal period which may result in anomalies in tooth size, shape, position, number, and structure (Basdra *et al.*, 2000; Baydas *et al.*, 2005; Garn *et al.*, 1965; Kotsomitis *et al.*, 1996; Sofaer, 1979). These anomalies may involve either one tooth or all the teeth or may be present as a part of any systemic disorder (Basdra *et al.*, 2000). Changes in the numberof teeth include supernumerary teeth (hyperdontia), i.e. excess teeth or hypodontia (less number of teeth or missing teeth). Anomalies of shape of teeth include microdontia and macrodontia. Anomalies of shape include gemination, fusion, root dilacerations, taurodontism, and

*Corresponding author: Abilasha, R.

Department of Oral and Maxillofacial Pathology, Saveetha Dendal College & Hospitals, Chennai, Tamilnadu concrescence. Gemination is defined as a single enlarged tooth or joined (double) tooth in which the tooth count is normal when the anomalous tooth is counted as one. Fusion is defined as a single enlarged tooth or joined (double) tooth in which the tooth count reveals a missing when the anomalous tooth is counted as one. tooth Taurodontism is a developmental anomaly of molar teeth in which the body of the affected teeth is very large with short roots and bifurcation near the apex. Dilaceration is any abnormal bend in the root or crown of a tooth. Radiographic and clinical examination will help dentists to diagnose these dental anomalies. The aim of the present study is to determine the presence of various developmental anomalies through examination of panoramic radiographs in a limited population.

MATERIALS AND METHODS

The study was conducted by examining 72 panoramic radiographs of patients who visited the outpatient department at

Saveetha Dental College and Hospitals. The radiographs were screened for the presence of any developmental anomaly such as congenitally missing teeth, impacted teeth, dilaceratedteeth, geminated and fused teeth. The data was tabulated and was analysed using SPSS (version20) software.

RESULTS

The study included examination of orthopantamograms of 72 patients of which 43 were male (60%) and 29 were female (40%). 41% out of 72 patients were diagnosed with congenitally missing teeth and 58% of patients had impacted teeth which is evident on radiographic examination. 37.5% of patients were diagnosed to have dilacerated roots. A small fraction of 16% patients were found to have taurodontism and supernumerary teeth.19% out of 72 radiographs revealed geminated teeth and 18% showed fused teeth.

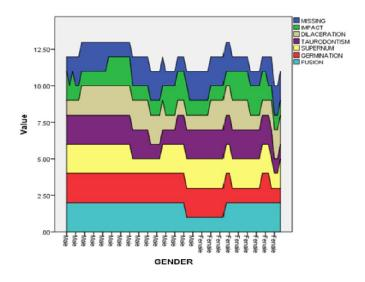

DISCUSSION

Dental anomalies may be expressed as changes in shape, size and structure (Garn et al., 1965). The aetiology of dental anomalies of number, size, position, as well as time of development may be genetic and/or hereditary (Baccetti, 1998; Mossey, 1999) These anomalies can complicatedental treatment if not identified accurately, therefore their presence should be thoroughly investigated during diagnosis and carefully considered during treatment planning. Studies have shown that variations in the prevalence of dental anomalies could be due to regional and racial differences (Salem, 1989; Sawyer et al., 1984). The prevalence of some abnormalities such as hypodontia and supernumerary teeth have been less in few studies as these studies were conducted without any radiographic assessment. A high prevalence of congenitally missing third molars and impacted third molars is reported in this study similar to the results reported in a few earlier studies. The present findings showed that the incidence of impaction was found to be 58% and that of congenitally missing molars was found to be 41% respectively. Supernumerary teeth or hyperdontia is an excess in tooth number and is a frequent finding in dental practice. The prevalence of hyperdontia is reported to be 16% in this study. Most supernumerary teeth are impacted

and asymptomatic and diagnosed incidentally only during radiographic examination. Panoramic radiographs are thus essential for the early detection of supernumerary teeth. The present study showed that the prevalence of various dental anomalies exhibit variations from other similar studies. The dissimilarities may be due to the sample selection, method of the study and area of patient selection. Early detection of dental developmental anomalies is very important, as they may lead to many unseen complications like tumours arising from impacted molars and malocclusion due to supernumerary teeth and also a poor periodontal status which may result in the mobility of the teeth. Dilacerated teeth may pose a problem during extraction and root canal treatment. Dental anomalies may pose a big problem in cases of planning an orthodontic treatment and the prognosis (Mossey, 1999; Ericson and Kurol, 2000; Peck et al., 1994; Baccetti, 1998). Diagnosis could be made at the radiological level; the earlier the diagnosis, the less risks related to treatment. While the overall prevalence of each of these anomalies in the dental clinic may be low, their presence may create a management problem or complicate treatment options for patients. Careful diagnosis simplifies the treatment plan and reduces complications. Many of the previous studies have been conducted based on clinical examination and have not employed the use of radiographs. This study includes the examination of 72 panoramic radiographs in addition to clinical examination which helps in quality diagnosis and treatment planning.

Conclusion

The present study aims to evaluate the frequency of occurrence of various developmental dental anomalies in a limited population. Impaction, congenitally missing teeth (hypodontia), root dilaceration, gemination and fusion were more common compared to other anomalies. Developmental anomalies are clinically evident abnormalities and sometimes may require the use of a radiograph for the detection. They may be the cause of various dental problems. Careful observation and appropriate investigations are required to diagnose the condition and provide quality treatment.

REFERENCES

- Baccetti T. 1998. A controlled study of associated dental anomalies. *Angle Orthod.*, 68:267-74.
- Baccetti, T. 1998. "A controlled study of associated dental anomalies," Angle Orthodontist, vol. 68, no. 3, pp. 267–274.
- Basdra E. K., M. Kiokpasoglou, and A. Stellzig, 2000. "The Class II division 2 craniofacial type is associated with numerous congenital tooth anomalies," *European Journal* of Orthodontics, vol. 22, no. 5, pp. 529–535.
- Baydas, B., H. Oktay, and I. M. Da^{*}gsuyu, 2005. "The effect of heritability on Bolton tooth-size discrepancy," *European Journal of Orthodontics*, vol. 27, no. 1, pp. 98–102.
- Ericson S. and J. Kurol, 2000. "Resorption of incisors after ectopic eruption of maxillary canines: a CT study," Angle Orthodontist, vol. 70, no. 6, pp. 415–423.
- Garn SM, Lewis AB, Kerewsky RS. 1965. X-linked inheritance of tooth size. *J Dent Res.*, 44:439-41.

- Garn S. M., A. B. Lewis, and R. S. Kerewsky, 1965. "X-linked inheritance of tooth size," *Journal of Dental Research*, vol. 44, pp. 439–441.
- Kotsomitis N., M. P. Dunne, and T. J. Freer, 1996. "A genetic aetiology for some common dental anomalies: a pilot twin study," *Australian Orthodontic Journal*, vol. 14, no. 3, pp. 172178.
- Mossey PA. 1999. The heritability of malocclusion: part 2. The influence of genetics in malocclusion. *Br J Orthod.*, 26:195-203.
- Mossey, P. A. 1999. "The heritability of malocclusion: part 2. The influence of genetics in malocclusion," *British Journal of Orthodontics*, vol. 26, no. 3, pp. 195–203.
- Peck, S., L. Peck, and M. Kataja, 1994. "The palatally displaced canine as a dental anomaly of genetic origin," Angle Orthodontist, Vol. 64, no. 4, pp. 249–256.
- Salem G. 1989. Prevalence of selected dental anomalies in Saudi Children from Gizan region. *Community Dent Oral Epidemiol.*, 17:162-3.
- Sawyer DR, Taiwo EO, Mosadomi A. 1984. Oral anomalies in Nigerian children. *Community Dent Oral Epidemiol.*, 12:269-73.14.
- Sofaer, J. A. 1979. "Human tooth-size asymmetry in cleft lip with or without cleft palate," *Archives of Oral Biology*, Vol.24, no.2, pp. 141–146.
