



International Journal of Current Research Vol. 10, Issue, 04, pp.68298-68300, April, 2018

## **CASE REPORT**

## HIATAL HERNIA AND ACUTE PANCREATITIS

# \*Elias Makhoul, Joe El Mir, Tania Loutfi and YaraAssaf

Department of Gastroenterology and Hepatology University Hospital Notre Dame de Secours, Byblos, Faculty of Medicine and sciences, Holy Spirit University of Kaslik Lebanon

# **ARTICLE INFO**

#### Article History:

Received 14<sup>th</sup> January, 2018 Received in revised form 28<sup>th</sup> February, 2018 Accepted 20<sup>th</sup> March, 2018 Published online 30<sup>th</sup> April, 2018

#### Key words:

Pancreatitis, hiatal henia, herniation.

### **ABSTRACT**

The hiatus hernia is defined by the permanent or intermittent protrusion of elements of the abdominal cavity into the chest through the diaphragmatic esophageal hiatus. The migration of the stomach may be accompanied by various other abdominal organs such as colon, splenic flexure, small intestine, omentum, pancreas. Although the majority of hiatal hernias are asymptomatic and incidentally discovered, life—threatening complications may occur. Pancreatitis is one of the complications. Its pathogenesis results from the obstruction of the distal pancreatic duct after the sliding of the pancreas into the thorax. In general asymptomatic hernia are treated supportively and symptomatic hernia are treated surgically according to the recommendations. We decribe a case of 24 year old symptomatic patient who was admitted with acute pancreatitis secondary to a massive incarcerated paraoesophageal hernia with pancreatic herniation. Following laparotomy and adequate therapy, she has recovered and has been discharged.

Copyright © 2018, Elias Makhoul et al. This is an open access article distributed under the Creative Commons Attribution License, which permits unrestricted use, distribution, and reproduction in any medium, provided the original work is properly cited.

Citation: Elias Makhoul, Joe El Mir, Tania Loutfi and YaraAssaf, 2018. "Hiatal hernia and acute pancreatitis", International Journal of Current Research, 10, (04), 68298-68300.

### INTRODUCTION

Diaphragmatic hernias have a wide spectrum of presentation according to the position of the gastroesophageal junction and the herniated stomach (Boyce et al., 2014). It can vary from sliding hiatus hernia (type I) which is the most common andgeneraly asymptomatic type (Shieman and Grondin, 2009) to paraesophageal hernia (type IV) wich is rare (Shieman and Grondin, 2009; Mitiek and Andrade, 2010; Awais and Luketich, 2009). Paraoesophageal hernia resulting from large defects in the diaphragmatic membrane can become larger with time (Boyce et al., 2014). Elective surgical repair, traditionally, is the best recommended approach when the patient is symptomatic (Chevallier et al., 2001). We describe the case of 24 year-old symptomatic women who was found to have type IV paraoesophageal hernia with herniation of the stomach, the omentum, the body and the tail of the pancreas and the duodenum and who has presented acute pancreatitis secondary to this phenomenon.

### Case report

A 24-year-old women without past medical history, was admitted for abdominal pain associated with multiple episodes of vomiting that started one day before admission.

## \*Corresponding author: Elias Makhoul,

Department of Gastroenterology and Hepatology University Hospital Notre Dame de Secours, Byblos, Faculty of Medicine and sciences, Holy Spirit University of Kaslik Lebanon. On clinical exam she had normal blood pressure, HR of 100 /min, 38.8C temperature, with soft abdomen and mild epigastric pain. The rest of the physical exam was unremarkable. Blood exams showed elevated white blood cells 15000U/L with 85 % of neutrophils, SGOT 75 U/L and lipase 3000 U/L. CT scan of chest/abdomen/pelvis with contrast showed a large hiatal hernia containing the stomach and the pancreas with peripancreatic fluid associated with acute pancreatitis without evidence of necrosis and a normal gallbladder (Fig:1). Esophagogastroduodenoscopy was done few days after admission and confirmed the presence of a big hiatal hernia. A surgery was performed after the resolution of the acute pancreatitis. During laparotomy, the stomach, duodenum and the pancreas were mobilized from the hiatal The diaphragmatic defect was repaired. No complications were noted post-surgery and the patient was discharged after two weeks.

# **DICUSSION**

Transhiatal herniation is the migration of the stomach into the thoracic cavity (Wang et al., 2017). Sex and age are risk factors (Wang et al., 2017; Jäger et al., 2013; Patel et al., 2016). It is more common in women (Patel et al., 2016). The etiology of hiatal hernia may remain unkown in most patients (Patel et al., 2016). Congenital weakness or large hiatus and any cause that induce an increased pressure in the intraabdominnal cavity such as coughing, pregnancy, delivery, asites, obesity may contribute to the pathogenesis of this condition (Patel et al., 2016).

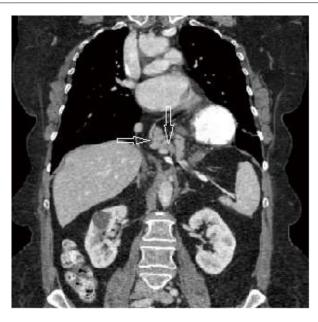

Figure 1. An intrathoracic herniation of the stomach and pancreas through the hiatus

Iatrogenic or traumatic hernias are rare (Patel et al., 2016). Western countries have higher incidence of hiatal hernia because of the fiber-depleted diet. In fact, it leads to a chronic constipation and straining during the defecation (Patel et al., 2016; Burkitt and James, 1973). Type IV paraesophageal hiatal hernia involving defects in the phrenoesophagealmembrane allows other intraabdominal organs to herniate into the chest. The most commonly involved organs are the colon, small bowel, and omentum (Boyce et al., 2014; Shieman and Grondin, 2009). When 30% of the stomach herniates into the chest the hernia is considered large (Patel et al., 2016). Pancreatic herniation in type IV hiatal hernia is extremely rare and can compromise the viability and function of the herniated organs (http://www.sages.org/meetings/annual-meeting/abstr acts-archive/giant-hiatal-hernia-with-pancreatic-prolapse-repo rt-of-a-case/; Cuschieri and Wilson, 1981; Kafka et al., 1994; Lu et al., 2015).

Hiatal hernia is a frequent finding in upper gastrointestinal endoscopy (Loffeld and Van der Putten, 2002). In contrast, transhiatal herniation of the pancreas is rarebeause the pancreas is located in the retroperitoneum (Chevallier et al., 2001). It maintains his location and anatomic contiguity with peritoneal organs in the abdomen due to its close relationship with peritoneal reflections and ligaments (Wang et al., 2017; Patel et al., 2016). The fixation of the pancreas is maintained by the suspensory ligament of the duodenum also known as ligament of Treitz which limits his movmentand herniation (Chevallier et al., 2001; Wang et al., 2017). Once the transverse mesocolon is overly stretched it leads to increased laxity of the posterior adhering fascia hence mobilization of pancreas (Patel et al., 2016). Many complications may occur: bleeding episodes due to esophagitis, ulcers, anemia, occlusion, volvulus and even perforation (Mitiek and Andrade, 2010; Patel et al., 2016; Rade and Lefevre, 2012). It's important to note that herniation of the pancreas without pancreatits has also been described (Rade and Lefevre, 2012; Gremmels et al., 2003; Katz et al., 2002). 16 cases were described in the literature in the period of 1958 to 2017 and only 7 cases with acute pancreatitis were reported (Wang et al., 2017). Many hypotheses explaining the pancreatitis in such herniation are proposed:

Parenchymal repetitive micro trauma from transhiatal sliding, intermittent stretching and traction of the vascular pedicle, volvulus or folding of the pancreatic duct and intraductal hypertension resulting in inflammation, incarceration and anoxic injury (Chevallier et al., 2001; Kafka et al., 1994; Rozas and González, 2010). Inflammatory changes suggestive of pancreatitis include presence of peripancreatic fluid and mesenteric stranding. (Oliver et al., 1990; Bawahab et al., 2009; Khanna and Finch, 2011). Patients may remain asymptomatic (Katz et al., 2002) or complain of symptoms such as: nausea, vomiting, dyspnea, cough, epigastric or chest pain, dyspepsia and symptoms of mechanical cholestasis such as jaundice, pruritis and diarrhea (Wang et al., 2017; Jäger et al., 2013). Labarotoryexamens and computed tomography of chest, abdomen and pelvis where necessary to confirm the diagnosis.

The use of manometry and ambulatory pH testing does not influence the management and therapeutical approach (Bawahab et al., 2009; Khanna and Finch, 2011). Management of acute pancreatitis secondary to pancreatic herniation is not well established because of limited cases (Wang et al., 2017; Patel et al., 2016). Generaly supportive treatment is indicated for asymptomatic patients and surgical correction is reserved for symptomatic younger patients with low perioperative risk (Chevallier et al., 2001; Wang et al., 2017; Patel et al., 2016; http://www.sages.org/ meetings/annual-meeting/abstractsarchive/giant-hiatal-hernia-with-pancreatic-prolapse-report-ofa-cas e/). Many approaches are available: transthoracic, transabdominal, and laparoscopic (Patel et al., 2016). Serious sequalae resulting from hiatal hernia type IV may occur and it's recommended to surgically repair all type IV hiatal hernia after the diagnosis. Choosing a conservative approach may also be underlined by the fact that the rate of recurrence is low and affected patients are mostly old and tend to have many comorbidities.

The therapeutic decision should be taken on a case by case basis (Wang et al., 2017; Patel et al., 2016). The purpose of surgery is to reduce the hernia and its contents into the subdiaphragmatic position without tension, than to excise the hernia sac, closure of the defect and finaly an antireflux procedure (Bawahab et al., 2009). The surgery, if delayed, may become more difficult because of advanced age and increased size of hernia (Boyce et al., 2014; Burkitt and James, 1973). Elective repair is the preferred approach to treat type IV hernias to prevent the development of serious complications in the future (Boyce et al., 2014; Patel et al., 2016). If the hernia is fixed emergently the surgery burden may induces a higher mortality rate (Boyce et al., 2014). Our patient has been evaluated with laboratory tests, computed tomography of chest, abdomen and pelvis and esophagogastroduodenoscopy. Despite the exclusion of all aetiological factors, establishing the sole mechanism of pancreatitis in pancreatic herniation remain challenging as any condition obstructing the pancreatic ducts can lead to acute pancreatits. The. After medical treatment of the acute pancreatitis, the patient was successfuly treated with a surgical repair of her paraoesophageal hernia.

## Conclusion

Large hiatal hernias with herniation of the pancreas are an uncommon condition. Acute pancreatitis is a rare complication of this pathology. Pancreatitis should be considered in patients with unexplainable abdominal and or chest pain associated with a large hiatal hernia.

Biology and CT scan must be performed to establish the diagnosis. After medical treatment of the acute pancreatitis, elective surgery is the treatment of choice for pancreatic herniation.

## REFERENCES

- Awais, O. and Luketich, JD. 2009. "Management of giant paraesophageal hernia." *Minerva Chir.*, 64. (PubMed)
- Bawahab, M., Mitchell, P., Church, N. and Debru, E. 2009. "Management of acute paraoesophageal hernia." *Surg Endosc.*, 23:255–9.(PubMed)
- Boyce, et al., 2014. "Acute Pancreatitis Secondary to an Incarcerated Paraoesophageal Hernia: A Rare Cause for a Common Problem." Clinical Medicine Insights., Case Reports, 7. (PubMed)
- Burkitt, D. P. and James, P. A. 1973. "Low-residue diets and hiatus hernia," *The Lancet*, vol. 302, no. 7821, pp. 128–130, (PubMed)
- Chevallier, P., Peten, E., Pellegrino, C., Souci, J., Motamedi, JP. and Padovani, B. 2001. Hiatal hernia with pancreatic volvulus: A rare cause of acute pancreatitis." *American Journal of Roentgenology*, vol. 177, (PubMed)
- Cuschieri, RJ. and Wilson, WA. 1981. "Incarcerated Bochdalek hernia presenting as acute pancreatitis." *Br J Surg.*, 68:669.(PubMed)
- Gremmels, JM., Broome, RD. and Fisher, KL. 2003. "Pancreatic herniation through the gastroesophageal hiatus: magnetic resonance imaging, magnetic resonance cholangiopancreatography, and computed tomography evaluation." *J. Comput. Assist. Tomogr.*, 27(4):616–8. (PubMed)
- Jäger, T., Neureiter, D., Nawara, C., Dinnewitzer, A., Ofner, D. and Lamadé, W. 2013. "Intrathoracic major duodenal papilla with transhiatal herniation of the pancreas and duodenum: A case report and review of the literature". World Journal of Gastrointestinal Surgery, vol. 5, no. 6. (PubMed)
- Kafka, NJ., Leitman, IM. and Tromba, J. 1994. "Acute pancreatitis secondary to incarcerated paraesophageal hernia." *Surgery*, 115:653–5. (PubMed)

- Katz, M., Atar, E. and Herskovitz, P. 2002. "Asymptomatic diaphragmatic hiatal herniation of the pancreas." *Journal of Computer Assisted Tomography*, vol. 26. (PubMed)
- Khanna, A. and Finch, G. 2011. "Paraoesophageal herniation: a review." *Surgeon*, (9):104–11. (PubMed)
- Loffeld, RJ. and van der Putten, AB. 2002. "Newly developing hiatus hernia: a survey in patients undergoing upper gastrointestinal endoscopy." *J Gastroenterol Hepatol.*, 17:542-4. (PubMed)
- Lu, LX., Payne, M. and Theobald, CN. 2015. "Education and imaging. Gastroenterology: Diaphragmatic herniation and pancreatitis." *J Gastroenterol Hepatol.*, (PubMed)
- Mitiek, M. and Andrade, R. 2010. "Giant hiatal hernia" *Ann Thorac Surg.*, 89.(PubMed)
- Oliver, MJ., Wilson, AR. and Kapila, L. 1990. "Acute pancreatitis and gastric volvulus occurring in a congenital diaphragmatic hernia." *J Pediatr Surg.*, 25. (PubMed)
- Patel, S., Shahzad, G., Jawairia, M., Subramani, K., Viswanathan, P. and Mustacchia, P. 2016. "Hiatus hernia: A rare cause of acute pancreatitis." *Case Rep Med.*, (PubMed)
- Rade, F. and Lefevre, JH. 2012. "Giant hiatal hernia with biliopancreatic duct dilatation." *Am Surg.*, 78(12):E534–5. (PubMed)
- Rozas, MG. and González, MM. 2010. "A rare complication of hiatal hernia." *Gastroenterology*, (PubMed)
- Shieman, C. and Grondin, SC. 2009. "Paraesophageal hernia: clinical presentation, evaluation, and management controversies." *Thorac Surg Clin.*, 19.(PubMed).
- Suzuki, K., Izumi, Y., Ryotokuji, T., Miura, A., Kato, T. and Tokura, M. "Giant hiatal hernia with pancreatic prolapse: report of a case," SAGES, http://www.sages.org/meetings/annual-meeting/abstracts-archive/giant-hiatal-hernia-with-pancreatic-prolapse- report-of-a-case/.
- Wang, J., Thaker, A., El-Nachef, W. and Rabindra, R. 2017. Watson. "Transhiatal herniation of the pancreas: A rare cause of acute pancreatitis." *ACG Case Rep J.*, 4. (PubMed)

\*\*\*\*\*