

Available online at http://www.journalcra.com

International Journal of Current Research Vol. 12, Issue, 11, pp.14869-14871, November, 2020

DOI: https://doi.org/10.24941/ijcr.40202.11.2020

RESEARCH ARTICLE

THE CASE OF THE KERATOCYST HISTOLOGICALLY ON THE MANDIBLE IS RADIOLOGICALLY PROVEN

Dr. Rosen Tsolov¹ and Assoc. Prof. Georgi Yordanov²

¹Department of maxillo-facial surgery, University Hospital "St. Georgi", Medical University of Plovdiv ²Department of Radiology, Dental Allergology and Physiotherapy", Faculty of Dental Medicine, Medical University of Plovdiv

ARTICLE INFO

ABSTRACT

Article History: Received 10th August, 2020 Received in revised form 17th September, 2020 Accepted 15th October, 2020 Published online 30th November, 2020

Key Words:

Odontogenic Keratocist, Surgical Treatement, Histological Confirmation, Fracture. In this report, we present a case of radicular keratocyst in a patient at the age of 46 who was admitted to the clinic for maxillofacial surgery with the formation of the mandible. The patient's jaw undergoes decompression to reduce the risk of fracture in emergency surgery. The diagnosis was confirmed by histological and radiological examination. One month after surgery, the cystic formation was removed without fracture, and no reconstruction plate was required.

INTERNATIONAL JOURNAL OF CURRENT RESEARCH

Copyright © 2020, Rosen Tsolov and Georgi Yordanov et al. This is an open access article distributed under the Creative Commons Attribution License, which permits unrestricted use, distribution, and reproduction in any medium, provided the original work is properly cited.

Citation: Dr. Rosen Tsolov and Assoc. Prof. Georgi Yordanov. 2020. "The case of the keratocyst histologically on the mandible is radiologically proven", *International Journal of Current Research*, 12, (11), 14869-14871.

INTRODUCTION

One of the most controversial pathological entities in the maxillofacial pathology is the odontogenic keratokist (OKC). The case presented is to a patient who, three years ago, after unsuccessful treatment and extracted lower molar, had an extirpated radicular cyst. The patient reported that the extraction wound was not healing and abscesses were present in the area. Radicular cysts originate from the epithelial remnants of the periodontal ligament as a result of inflammation and associated infiltration of inflammatory cells, which is usually a result of pulp necrosis. Radicular and residual cysts are the most common cystic lesions of the jaws. The residual cyst appears after tooth extraction in edentulous areas, with the most common clinical symptom being painless swelling (Ezsia's, 1994). The most common location of radicular cysts is the upper jaw, in the premolar area (Gerhards, 1998), while the residual cyst is of symptomatic appearance and location in the anterior region of the lower jaw (Boffano, 2013). The treatment procedures for OKC remain a matter of controversy.

Department of maxillo-facial surgery, University Hospital "St. Georgi", Medical University of Plovdiv.

To our knowledge, there is no proof in the literature to guide surgeons in the decision of the best treatment. Professionals draw conclusions based upon their own medical experience when deciding on the most appropriate or commonly-used treatment procedure, enucleation (Coletti, 2008). It is linked to great percentage of relapse. Decompression and а marsupialization are put into practise as conservative treatments for OKC (Worrall, 1992). A number of clinicians do not agree with the use of these techniques, basing their statement on the possibility of residual cystic tissue remaining, which might subsequently facilitate recurrence. For that reason, a more aggressive manner mightdecrease the danger of relapse. It is suggested that aggressive resection should be restricted only to CCCs that have developed more than twice or the ones that have experienced malignant transformation. Radical excision (Worrall, 1992) is recommended as the decision for treatment for CCCs that have been cortically perforated, while Gosau et al. (2010) report enucleation plus curettage with cure solution resulting into a recurrence rate statistically worthy of comparison to resection excision. Jackson et al. (1993) identify that the complete excision of OKC is correlated tosoft tissue involvement. Hence, there is instability in the decision-making pattern for resection of surgical approaches differ between treatment, also, conservative and more aggressive treatments (Gosau, 2010).

^{*}Corresponding author: Dr. Rosen Tsolov,

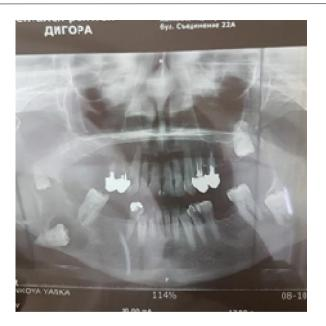

Fig.1. Cyst on admission

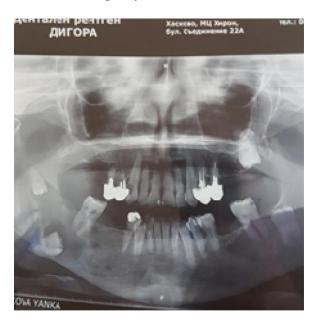

Fig.2.Cyst during decompression

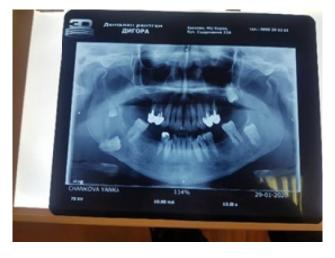

Fig. 3. The cyst after decompression

The purpose of current report is to resent a method of intervention in the case of a diagnosed patient with a mandibular keratocyst.

MATERIALS AND METHODS

The case presented is to a patient who, three years ago, after unsuccessful treatment and extracted lower molar, had an extirpated radicular cyst. The patient reported that the extraction wound was not healing and abscesses were present in the area. She underwent a biopsy, resulting in fat and muscle fibroids with necrotic changes and hemorrhages. The patient undergoes decompression intervention and surgical treatment to remove cystic formation. According to anamnezical data three years ago, due to unsuccessful treatment and lower molar extraction, a radicular cyst was extracted. The patient reported that the extraction wound was not healing and abscesses were present in the area. She consulted an oral surgery specialist who took an incisone biopsy and the result was soft tissue, fat, muscle and fibrotic tissue with necrotic changes and bleeding. When the patient was admitted to the clinic, we considered this result to be unreliable and therefore took a re-incision biopsy, which proved the presence of a mandible cyst. The patient is very concerned that surgery will result in a fracture of the mandible. The patient is informed that such a complication may occur in such cases. As a treatment plan, it was selected in the first stage to decompress the entity under local anesthesia and to install a tubing to reduce volume, as well as to avoid high tension and possible fracture of the mandible. One month after the intervention, the patient underwent surgical treatment to remove the cystic formation, which did not produce a fracture and did not require the placement of a reconstructive plaque and bone graft removal from a crystalline iliac.

RESULTS

The cystic formation is removed without jaw fractures and without the need for placement of a reconstructive plate. A bone graft was obtained from the cyst or iliac for histological confirmation of the diagnosis. The histological result after surgery confirms the diagnosis of a keratokist of the mandible on the right.

DISCUSSION

One of the most controversial pathological entities in the maxillofacial pathology is the odontogenic keratokist. Awareness of CCP treatment methods has developed over the last thirty years, however, the outcomepersists to be controversial. Basis of this is that the lining of the OKC is generally thin and elastic, removing the cyst in one piece could be difficult, especially for large OKCs with multilocular lesions. Application of adjunctive therapy procedureswould frequently followenucleation and reduce the incidence of relapses by up to 10%. Decompression and marsupialization are put into practise as conservative treatments for OKC, each one of which are beneficial in certain cases (Coletti, 2008). Both of the techniques present with the advantages of vastlydecreasing the volume of the cyst and the risk of injury to specific structures, including teeth or the lower dental nerve (Gerhards, 1998). After marsupialization, the OKC wall in most casesexperiences histological and immunohistochemical alterations and might transform into a normal oral mucosa without inherent aggressive factors, that could explain the lower recurrence rates in patients treated through this method (Gosau, 2010). Nevertheless, the twomeans require a prolonged period of treatment with multi-level procedures.

The high proportion of cases of OKC recurrences explains the trend of some surgeons to terminate the disease through a single radical surgical approach.

Conclusion

Dontogenic keratocyst requires a longer treatment period with multistep procedures. The disease requires well-conducted randomized controlled clinical trials. In practice, both conservative and more aggressive methods of surgical treatment are encountered, and it is more acceptable to start with a conservative approach. Long-term monitoring of the patient's condition is an important observation for possible relapse.

REFERENCES

- Ezsia's A, Sugar AW. Pathologic fractures of the mandible: a diagnostic and treatment dilemma. *Br J Oral Maxillofac Surg.*, 1994;32:303–6.
- Gerhards F, Kuffner HD, Wagner W. Pathological fractures of the mandible. A review of the etiology and treatment. *Int J Oral Maxillofac Surg.*, 1998;27:186–90.

- Coletti D, Ord RA. Treatment rationale for pathological fractures of the mandible: a series of 44 fractures. *Int J Oral Maxillofac Surg.*, 2008;37:215–22. doi: 10.1016/j.ijom.2007.09.176
- Boffano P, Roccia F, Gallesio C, Berrone S. Pathological mandibular fractures: a review of the literature of the last two decades. *Dental Traumatology.*, 2013;29:185-96. doi: 10.1111/edt.12028.
- Worrall SF: Recurrent odontogenic keratocyst within the temporalis muscle. *Br J Oral Maxillofac Surg.*, 30: 59-62, 1992.
- Gosau M, Draenert FG, Müller S, Frerich B, Bürgers R, Reichert TE and Driemel O: Two modifications in the treatmentof keratocystic odontogenic tumors (KCOT) and theuse of carnoy's solution (CS)-a retrospective study lastingbetween 2 and 10 years. *Clin Oral Investig.*, 14: 27-34, 2010.
- Jackson IT, Potparic Z, Fasching M, Schievink WI, Tidstrom K and Hussain K: Penetration of the skull base by dissecting keratocyst. *J Craniomaxillofac Surg.*, 21: 319-325, 1993.