

REVIEW ARTICLES

Available online at http://www.journalcra.com

International Journal of Current Research Vol. 13, Issue, 03, pp.16800-16804, March, 2021

DOI: https://doi.org/10.24941/ijcr.41078.03.2021

INTERNATIONAL JOURNAL OF CURRENT RESEARCH

OPEN ACCESS

ANESTHETIC PLAN FOR REVASCULARIZATION IN KAWASAKI DISEASE WITH SEVERE LEFT VENTRICULAR DYSFUNCTION DEPARTMENT OF CARDIAC ANESTHESIOLOGY

*Dr. Abhishek Verma, Dr. Tanya Chhauda, Dr. Garima Harbola, Dr. Deepika Gehlot and Dr. Ram Kiran, K.S.

Senior Resident DM cardiac anaesthesia, cc, Ahmedabad

ARTICLE INFO

ABSTRACT

Article History: Received 15th December, 2020 Received in revised form 24th January, 2021 Accepted 19th February, 2021 Published online 30th March, 2021

Key Words: Kawasaki Disease, Severe Left Ventricular Dysfunction, Arterial Grafting. **Introduction:** -The purpose of this case presentation is to convey the importance of anesthetic plan in pediatric Kawasaki disease patients who present with severe left ventricular dysfunction. **Case:** A 2 year old male presented with an episode of respiratory failure of unknown etiology. The patient was transferred from an outside facility to our institute for respiratory failure of unknown etiology with cardiomegaly in chest x- ray. **Management and outcome:** Following initial stabilization the patient remained dyspneic. In the emergency department a bedside chest x-ray demonstrated cardiomegaly. A formal cardiac transthoracic echocardiography was obtained which demonstrated findings of coronary vessel aneurysm and hypokinetic myocardium. The patient was transferred to pediatric cardiothoracic surgery after confirming left anterior descending artery(LAD) occlusion with retrograde filling form right coronary artery. His abnormality was ultimately repaired by arterial grafting. **Discussion:** The majority of congenital heart diseases are diagnosed near the time of birth but may present suddenly in otherwise well pediatric patients. Clinical suspicion for heart disease should be in the differential diagnosis of an unresponsive pediatric patient without cardiac murmur and respiratory failure. We review the presentation and clinical findings in patients with Kawasaki disease with severe left ventricular dysfunction.

Copyright © 2021. *Abhishek Verma et al. This is an open access article distributed under the Creative Commons Attribution License, which permits unrestricted use, distribution, and reproduction in any medium, provided the original work is properly cited.*

Citation: Dr. Abhishek Verma, Dr. Tanya Chhauda, Dr. Garima Harbola, Dr. Deepika Gehlot and Dr. Ram Kiran, K.S. "Anesthetic plan for Revascularization in Kawasaki disease with severe left ventricular dysfunction Department of cardiac anesthesiology,", 2021. International Journal of Current Research, 13, (03), 16800-16804.

INTRODUCTION

Kawasaki disease, initially called mucocutaneous lymph node syndrome (MLNS or MCLS) was reported by Kawasaki in 1967 (1) as a new pediatric disease entity (2). It causes a variety of symptoms and signs, such as high fever, conjunctive injection, a skin rash like measles, red swollen lips, strawberry tongue, cervical lymph node swelling and desquamation of the fingertip skin, which mostly regress spontaneously within 2 weeks (but sometimes symptoms last over a month) unless rupture or obstruction of coronary aneurysms supervene at the acute phase of the illness. The current death rate at the acute phase is approximately 0.05B0.1% following the induction of high-dose intravenous c-globulin therapy (3,4). Laboratory examinations reveal an elevation of C-reactive protein, white

*Corresponding author: Dr. Abhishek Verma,

Senior resident DM cardiac anaesthesia, Mehta institute of cardiology and research centre, Ahmedabad.

blood cell count, erythrocyte sedimentation rate and platelet count and a decrease in hemoglobin level and serum albumin. Recently it was found that the varieties of symptoms described above are related to hypercytokinemia activated in the acute inflammatory phase of Kawasaki disease. Elevations of interleukins 1, 2, 6, 8, 10, interferon and tumour necrosis factor- are noted in almost all children with this disease (5,6). This syndrome is always preceded by symptoms like upper respiratory infection, but any causative agents such as bacteria, mycoplasma and viruses have not yet been identified. However, recently it has been reported that bacterial superantigens may be related to the etiology of systemic vasculitis of Kawasaki disease (7). Although Kawasaki disease is currently seen worldwide, it is apparent that the disease is more predominant in Orientals than in Caucasians (8), so some genetic predispositions may be related to the etiology of vasculitis, but nothing has been confirmed at the present time. In Japan, more than 150 000 patients have been documented to date and over 8000 new patients were found in a single year (2001).

The most common age for the onset of the disease is 1 year old. It usually occurs in children less than 4 years old, but sometimes it occurs in adolescents. The gender distribution is 1.5 male dominant. Regarding the treatment for acute illness, aspirin has been used since 1977 with a resultant coronary artery aneurysm or ectasia (at 1 month after the onset) occurring in approximately 20% of patients. Since 1982, highdose intravenous IgG-globulin administration (200-400 mg/kg for 5days) has been introduced with a resultant occurrence of coronary artery sequel (at 1 month) being reduced to 7% of patients. However there are still many children who develop coronary aneurysms over 7-8mm in diameter (giant aneurysms) that will frequently result in coronary artery stenosis or obstruction in 1 to 20 years. Although the etiology of the disease remains unknown, its serious complications (coronary aneurysm formation and subsequent coronary arterial obstructive lesions) have been proved to cause ischemic heart disease in children. Although the incidence of pediatric ischemic heart disease is fortunately low (2-3% of patients with Kawasaki disease), once the serious coronary arterial lesions develop into pediatric myocardial infarction, the prognosis is more serious than previously imagined.

CASE REPORT

This was a 2.9 year male patient hospitalized for high grade fever, mild dyspnea and later diarrhea . He had same episode 4-5 times in past . He hospitalized almost every time and routine blood investigation was done and everything was within normal limit. After 8-10 day of symptomatic medical management patient relived and discharged, he also had muscle tightness during course of disease and skin exfoliation also seen over palm and sole. During last time of admission symptom was not relieved and severe dyspnea and grunting was present for that patient was referred to otorhinology department for any upper respiratory tract infection where sinuses was examined and chext ray was done.

They found that there was increased mucosal dryness and mucosal thickening which was not cause of dyspnea and chext ray clearly shows cardiomegaly C/T ratio > 0.5. Then patientreferredto our institutefor futher evaluation and management. Here patient admitted in ICU and ECG and TTE was done. TTE shows situs solitus, levocardia, ivc and svc drain to RA and all pulmonary vein drain to LA, AV- VA concordance, PFO present with left to right shunt , IVS intact , dilated LA and LV , no TR and No MR , No PAH , moderate LV dysfunction ,EF - 42% ,FS - 20 %, Dd/Ds - 41/33 mm, hypokinetic LAD and LCx territory, dilated RCA with fusiform aneurysm of RCA ,RCA at (origin -3.3mm, aneurysm -5.8mm, distal RCA - 4.2mm), dilated LMCA with large aneurysm of LMCA, LMCA at (origin -4mm LMCA aneurysm - 6.7 mm), left aortic arch, no PDA and co-arctation (suggestive of old kawasaki disease) and ECG shows regular, narrow complex QRS, with T-wave inversion in anterior lead later multislice CT angiography was done which shows LMCA aneurysm (post ostel fusiform aneurysm dilation of 9*9 mm) LAD not opacified (suggestive of complete occlusion)circumflex appear normal, RCA aneurysm (oeteo- proximal fusiform aneurysm dilation ; max size 7*6 mm) . Invasive coronary angiography was done to confirm CT finding and LAD obstruction, which also shows the same result. Coronary revascularization was planned.

PRE OP MANAGEMENT

During PAC patient was stable, no sign of any active disease, vital sign within normal limit.If patient had sign of active kawaski disease (polymorphic rashes, change in mucosal membrane and extremities, conjuctival erythema, cervical lymphoadenopathy) then we had to manage symptomatically and with immunoglobulin before taking in OT.

INTAROPRATIVE MANAGEMENT

After shifting to OT, all ASA standard monitor attached, inhalational induction 4 % sevoflurane plus 100% oxygen was performed and 22G I.V peripheral cannula placed in right upper limb and mild sedation of midazolam 0.05mg/kg ,fentanyl5µg/kg and vecoronium 0.1mg/kg loading given . Assisted ventilation with face mask continue till 3 min during that radial line of 22G in right forearm placed and attached to transducer and invasive blood pressuremonitored, then patient intubated with 5.5mm ID endotracheal tube after direct laryngoscopy and tube fixed at 14 cm at right oral commissar, equal air entry confirmed in both lung. It was connected to anaesthesia workstation on pressure controlled ventilation mode (with setting of: - Pinsp 14 cmH2O, respiratory rate 20 breath per minute, PEEP 3cmH2O, I: E ratio 1:2, FiO2 50 %). Then 5 FR CVP line placed in right internal jugularvein. Appropriate inotropic support wasattached and distal port attached to transducer for CVP monitoring. Patient was catherize with foleys catheter of 8 fr for urine outputmonitoring.

ECG, Pulseoximetery, IBP, CVP, Temperature, Capnography, spirometery, gas analyzer, airway pressure, all displayed on monitor. The anaesthetic maintenance was performed with 1.5-2% sevoflurane, fentanyl repeated 10 µg every 30 min and vecuronium in 45 min. Transesophageal echocardiography was done which shows severe left ventricular dysfunction with EF = 10-15 % with global hypokinesia more over to distribution of LAD . Levosimendane started intraoperatively. Painting and draping of recommended part was done in sterile manner and surgery started with additional 20 µg of fentanyl was given before incision and baseline ACT measured. After sternotomy, all cardiac structure and artery was examined there is no evidence of cardiac anomaly only ectasia of RCA and LMCA seen and plan to do LIMA to LAD graft. Patient positioned for LIMA extraction and 100u/kg heparin given, after good extraction patency and flow was confirmed. Aortic and right atrial cannula placed after giving full dose of heparin of 400u/kg; cardiopulmonary bypass was established with moderate hypothermia and alphastat gas handling and 100 ml PCV used in priming along with priming solution; for myocardial protection, cold antegrade blood cardioplegia was given; for renal protection 0.5 g/kg mannitol was given on CPB.

LIMA to LAD was grafted successfully then hot shot given and re-warming started. Under stable condition of sinus rhythm, temperature (36 0 C) hematocrit (34 %), stable hemodynamic and acid base balance, CPB discontinued without any event. Venous and Arterial cannula were removed, the effect of heparin was reversed with protamine with ACT of 128 s. When surgery finished patientshifted to post op PICU, on controlled ventilation with infusion of adrenaline 0.03- 0.1 µg/kg/min.





POST OPERATIVE MANAGEMENT

In picu vital was stable on adrenaline, levosimendane, noradrenaline infusion. Dexmeditomidine was started at variable dose of 0.5 µg/kg/min. Patient was ventilated for one day. Fluid given according to body surface area. TTE done on 2nd day which shows improvement in heart contractility.Inotropic support was tapered off according to mean blood pressure and hemodynamic stability. Unfractioned heparinwas given at 10 IU/kg/hr with subsequent adjustment according to APTT.When hemodynamic and arterial blood gas was within normal limit and follows extubation criteria. Then, we slowly wean off ventilator according our institutional protocol and extubated successfully on 2nd day.

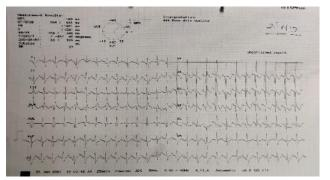

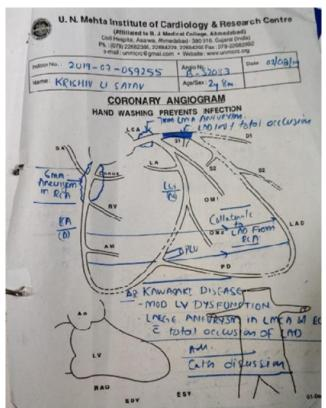

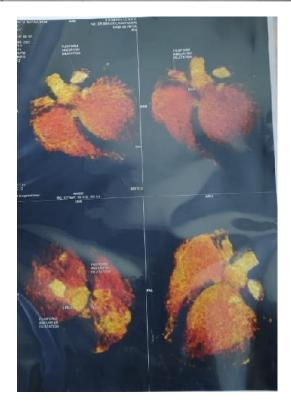

		ary Anglat	des ded searchers 1
PTCAJLAD	a Galding Catholer 1		Guidewire die # langth
PTCA/CAI	Raflann i Inflations	theme	Pressure Pressure
	wiert(4):		
VALUED		Batheen Size	Langth Longton - no
	Phone three		
Report :			
	Catheter Course:		
	Catholor Courses		
			in cont
	Right Femoral Artery: SF sheat	u-> DiW-> virtu-> voit	10.1004
			Land Contractor
	Procedure: RCA hookest with 4F	OR catholer, left system	can not be hooked, non-sele
	shoot taken with 4F LIMA kent i	n left coronary cusp	
		,	
LMCA	: Large aneurysm of size 7 mm		
LAD	r Proximal total occlusion with rotr	ugrade filling from RCA	
		and a second second	
LCX	(Normal		
RCA	Proximal large aneurysm of 6 mm		
	and a second pair of a fill		
LV Angle (Not done		
Renal :	Not done		
	and sume		
Final Diagn	osis;		
CAD : X	AWASAKI Disease		
м	ederate LV Dysfunction		
м	ederate LV Dysfunction	h lan Luca	
M La	ederate LV Dysfunction inge aneurysm of RCA & LMCA wit	h LAD total occlusion	
M La	ederate LV Dysfunction inge aneurysm of RCA & LMCA wit	h LAD total occlusion	
M La Recommenda	ederate LV Dysfunction inge aneurysm of RCA & LMCA wit	h LAD totar occlusion	
M La Recommenda	oderate LV Dysfunction Inge anourysm of RCA & LMCA wit ation:	h LAD total occlusion	
M La Recommenda	oderate LV Dysfunction Inge anourysm of RCA & LMCA wit ation:	h LAD total occlusion	
M La Recommenda	loderate LV: Ovsfunction Inge aneurysm of RCA & LMCA wit etion: IN discussion		wh Centre
M La Recommenda	loderate LV: Ovsfunction Inge aneurysm of RCA & LMCA wit etion: IN discussion		rch Centre
M La Recommenda	loderate LV: Ovsfunction Inge aneurysm of RCA & LMCA wit etion: IN discussion	Tardiology & Resea	rch Centre
M La Recommenda	oderate LV Dysfunction Inge anourysm of RCA & LMCA wit ation:	Cardiology & Resear	
M La Recommenda Car	oderate LV Dysfunction Inge aneurysm of RCA & LMCA wit ation; In discussion U. N. Mehta Institute of C Calibration on 1.th Division 21. Aamon, 2007 Phone, 1075 (2005), 233 Phone, 1075 (2005), 235 Phone, 1075 (200	Cardiology & Resear Internet Status, Almeiteter Internet Status, Danois Guiger Landon Internet Status, Casedo Status, Cardio Internet Status, Casedo Status, S	17-141-2019 11:19
M La Recommend, Cat Marie Mane ;	uderate LV Dysfunction Inge aneurysm of RCA & LMCA wit atlen; In discussion U. N. Mehta Institute of C Cambrand with 1 th DVI Hery LL Asamon, 2007 Phases, 2017	Cardiology & Resear	17-441-2019-11:19 27-441-2019-15:42
M La Recommenda Cal Alante Aname ; astent ID ;	Inderate LV Dysfunction Inge aneurysm of RCA & LMCA with atlen; In discussion U. N. Mehta Institute of C Cambrand with 1 in Dividence 1019 200305, 223 Phenes 1019 200305, 223 menal - ceretorologinal los KRUSHTY LUNESE SATAV	Cardiology & Resear refere cities standard refere cities standard refere control of the standard reference of the standard of the reference of the standard of the Advice Date i	17-441-2019 11:19 27-441-2019 15:42 OED/2010/0/155488
M La Recommend. Cat Marten Name : advert Name : advert ID : gelSex :	oderate LV Oysfunction Inge anaurysm of RCA & LMCA with etion; In discussion U. N. Mehta Institute of C Constitution van Lak Different Office 2005/09, 223 Phones (075) 2005/09,	Cardiology & Research relies cline cline relies a function relies cline relies cline relies a function relies a function	27-441 2019 11:19 27-441-2019 18:42 OFD/28180730155488 Dr.Bhavik Champanen
M La Recommend. Cat Malent Name : astert Name : astert ID : gelSex :	oderate LV Oysfunction Inge anaurysm of RCA & LMCA with etion; In discussion U. N. Mehta Institute of C V. Mehta Institute of C V. Mehta Institute of C V. Mehta Institute of C Mehtaman with J Phones (Brig 2005)95, 223 grad Control Control Control Control KRISHIV UMERS: SATAV UNIX-2019-30-408255	Cardiology & Research entre cities, Annetatum Hilds, Jacob Fan (1997) 2020 Hilds and Control (1997) Advice Date : Report Date :	27-4a) 2019 11:19 27-14-2019 15:42 OFD/2010/07/00155488 Dr.Bhavik Champaneri (AP, DM Faediatio Corticlogy) (G-24663)
M La Recommenda	oderate LV Oysfunction Inge anaurysm of RCA & LMCA with etion; In discussion U. N. Mehta Institute of C Constitution van Lak Different Office 2005/09, 223 Phones (075) 2005/09,	Cardiology & Research relies cline cline relies a function relies cline relies cline relies a function relies a function	27-441 2019 11:19 27-441-2019 18:42 OFD/28180730155488 Dr.Bhavik Champanen
M La Recommend. Cat Marten Name : advert Name : advert ID : gelSex :	oderate LV Oysfunction Inge anaurysm of RCA & LMCA with etion; In discussion U. N. Mehta Institute of C Constitution van Lak Different Office 2005/09, 223 Phones (075) 2005/09,	Cardiology & Research relies cline cline relies a function relies cline relies cline relies a function relies a function	27-4a) 2019 11:19 27-14-2019 15:42 OFD/2010/07/00155488 Dr.Bhavik Champaneri (AP, DM Faediatio Corticlogy) (G-24663)
H La Recommendu Cat Elect Name : alect Name : alect Name : alect Name : dered By :	oderate LV Oysfunction Inge anaurysm of RCA & LMCA with etion; ID discussion U. N. Mehta Institute of C Vitalization (Constitution) Methods (Constitution) Phones (Drig 2005095, 220 Phones (Drig 2005095, 220 Wall Constructions) RRMSHIY UNESE: SATAV UNIX-2019-37-1109/255 29 Bim/Make Dr. Goote & Taxma(G-17684)	Cardiology & Research relies cline Annetatur relies a finite and the relies a finite and the relies and th	27-491-2019-11:19 27-34-2019-15-42 OFD/001007/00155480 De.Blanck Champaneri (AP, D& Pandattie Cartilology) (G-2460)
M La Recommend. Cal Actest Name : adcest Name : adcest Name : adcest Name : adcest Name : adcest Name : adcest Name :	oderate LV Oysfunction Inge anaurysm of RCA & LMCA with etion; In discussion U. N. Mehta Institute of C Constitution van Lak Different Office 2005/09, 223 Phones (075) 2005/09,	Cardiology & Research relies cline Annetatur relies a finite and the relies a finite and the relies and th	27-491-2019-11:19 27-34-2019-15-42 OFD/001007/00155480 De.Blanck Champaneri (AP, D& Pandattie Cartilology) (G-2460)
H La Recommende Cat Marcel Name ; altent Name ; altent No polisik ; derrod By ; derrod By ;	oderate LV Oysfunction Inge anaurysm of RCA & LMCA with etion: Th discussion U. N. Mehta Institute of C Comment (Display anama, or Phones, (Display anama, or Phone	Cardiology & Research relies cline Annetatur relies a finite and the relies a finite and the relies and th	27-491-2019-11:19 27-34-2019-15-42 OFD/001007/00155480 De.Blanck Champaneri (AP, D& Pandattie Cartilology) (G-2460)
H La Recommend. Can Exercited and the postar is adverted by : adverted by : adverted by : adverted by :	Inderate LV Oysfunction Inge anaurysm of RCA & LMCA with etion; Th discussion U. N. Mehta Institute of C Constitute of C C Constitute of C C Constitute of C C C C C C C C C C C C C C	Cardiology & Research relies cline Annetatur relies a finite and the relies a finite and the relies and th	27-491-2019-11:19 27-34-2019-15-42 OFD/001007/00155480 De.Blanck Champaneri (AP, D& Pandattie Cartilology) (G-2460)
H La Recommend. Cal Electronic Cal Marcel ID : geSex : adered ID : geSex : adered ID : set Recetts ist Recetts isto finding: :	Inderate LV Oysfunction Inge anaurysm of RCA & LMCA with etion; Th discussion U. N. Mehta Institute of C Constitution of the Constitution of the Constitution of the Constitution of the Constitution of the Constitution of the Memory Byte States Constitution of the Memory Byte States 29 Bit/Mate Dr. Goots 3 Tanna(3-17084) ED-ECHO (without Plate Spc2: 37 %, WL 72 Kg Vissersamed Stus Solius	Cardiology & Research relies cline Annetatur relies a finite and the relies a finite and the relies and th	27-491-2019-11:19 27-34-2019-15-42 OFD/001007/00155480 De.Blanck Champaneri (AP, D& Pandattie Cartilology) (G-2460)
A La Recommende Car Electronic Car Electronic Car Alert Name ? Alert Nalert Name ? Alert Name ? Alert Name ?	oderate LV Oysfunction Inge anaurysm of RCA & LMCA with etion; Th discussion U. N. Mehta Institute of C Oxford States of C Dy Hong tal. Anone, M Phones, 0573 2000395, 223 area; Coreford States RMISHIY UMERIE SATAV UNN-2019-37 (119755 2 7 Bm/Make Dr. Goets 3 Tama(3-17064) 2D-ECHO (without Plate Spc2: 97 %, WE 72 Kg Viscerashia Stus Solius Levoparda	Cardiology & Research relies cline Annetatur relies a finite and the relies a finite and the relies and th	27-491-2019-11:19 27-34-2019-15-42 OFD/001007/00155480 De.Blanck Champaneri (AP, D& Pandattie Cartilology) (G-2460)
A La Recommende Car Electronic Car Electronic Car Alert Name ? Alert Nalert Name ? Alert Name ? Alert Name ?	ederate LV Dysfunction Inge anaurysm of RCA & LMCA with atton; Th discussion U. N. Mehta Institute of C Calification (California) Memory (California)	Cardiology & Research relies cline Annetatur relies a finite and the relies a finite and the relies and th	27-491-2019-11:19 27-34-2019-15-42 OFD/001007/00155480 De.Blanck Champaneri (AP, D& Pandattie Cartilology) (G-2460)
A La Recommende Car Electronic Car Electronic Car Alert Name ? Alert Nalert Name ? Alert Name ? Alert Name ?	boderate LV Oysfunction Inge anaurysm of RCA & LMCA with etion; In discussion U. N. Mehta Institute of C Vertification of the second of	Cardiology & Research relies cline Annetatur relies a finite and the relies a finite and the relies and th	27-491-2019-11:19 27-34-2019-15-42 OFD/001007/00155480 De.Blanck Champaneri (AP, D& Pandattie Cartilology) (G-2460)
A La Recommende Car Electronic Car Electronic Car Alert Name ? Alert Nalert Name ? Alert Name ? Alert Name ?	bolerate LV Oysfunction Inge anaurysm of RCA & LMCA with etion; ID discussion U. N. Mehta Institute of C Vertification of the second of	Articlology & Research Market Centers Annetabell Market Sector (General State (General State) Artice Date : Report Date : Visit No. : Performed By) - 2D Echocoardiog	17-141-2019 11:19 27-34-2019 11:42 OPD/28-1007.09135480 DB-Bhow Champaneti Cardiology (G-2146) AMMANA MANA MANA Praphy Report
A La Recommende Car Electronic Car Electronic Car Alert Name ? Alert Nalert Name ? Alert Name ? Alert Name ?	bolerate LV Oysfunction Inge anaurysm of RCA & LMCA with etion; ID discussion U. N. Mehta Institute of C Contemporation of the second of	Articlology & Research Market Centers Annetabell Market Sector (General State (General State) Artice Date : Report Date : Visit No. : Performed By) - 2D Echocoardiog	17-141-2019 11:19 27-34-2019 11:42 OPD/28-1007.09135480 DB-Bhow Champaneti Cardiology (G-2146) AMMANA MANA MANA Praphy Report
A La Recommende Car Electronic Car Electronic Car Alert Name ? Alert Nalert Name ? Alert Name ? Alert Name ?	U. N. Mehta Institute of C California Marken and ACA & LMCA with etion: Marken and ACA & LMCA with etion: Marken and ACA & LMCA with California California California California California California California DE: Goeta 3 Tanna(3-17084) CD-ECHO (without Plate Spo2: 97 %, ML 72 Kg Viseoroated Stut Solidus LC, SVC -> RA AL PVS -> 1.A AV - VI Concordonce MO - PTC with L-> R afunt MS - Friat Diated LA & LV No RPA.	Cardiology & Respon Head and the second sec	17-141-2019 11:19 27-34-2019 11:42 OPD/28-1007.09135480 DB-Bhow Champaneti Cardiology (G-2146) AMMANA MANA MANA Praphy Report
A La Recommende Car Electronic Car Electronic Car Alert Name ? Alert Nalert Name ? Alert Name ? Alert Name ?	Underste LV Oysfunction Inge anaurysm of RCA & LMCA with etion; In discussion U. N. Mehta Institute of C Management of the second of the	Cardiology & Research Cardiology & Research International Constitution (International Constitution (International Constitution) Antisz Dawie : Report Dawi : Visit No.: Performed By) - 2D Echocardiog	17-141-2019 11:19 27-34-2019 11:42 OPD/28-1007.09135480 DB-Bhow Champaneti Cardiology (G-2146) AMMANA MANA MANA Praphy Report
A La Recommende Car Electronic Car Electronic Car Alert Name ? Alert Nalert Name ? Alert Name ? Alert Name ?	deferate LV Oysfunction Inge anaurysm of RCA & LMCA wit etion: ID discussion U. N. Methta Institute of C Di Hospital Anama of Phenes, 0513 2000055, 223 email: contrological anama (3-17864) RNUSHIV UNESE: SATAV UNN-2019-37-00935 29 Bim/Alae Dr. Geeta 3 Taama(3-17864) RD-ECHO (without Plate Geo2: 97 %, WE 72 Kg Viserosins Suitus Solitus tevypards ICC, SYC -> RA AI PVy -> 1 A VC, VA Concordance RG, SPT 0 with L-> R shund No PAH Diand LA & LV No PRH Diand LA & LV No Prive Diand Chair Diand LA & LV No Prive Diand Chair Diand LA & LV No Prive Diand Chair Diand LA & LV No Prive Diand Chair Diand LA & LV No Prive Diand Chair Diand LA & LV No Prive Diand Chair Diand LA & LV No Prive Diand Chair Diand LA & LV No Prive Diand Chair Diand LA & LV Diand LA & LV Diand LA & LV Diand LA & LV Diand LA & LV Diand LA & LV Diand LA & LV Diand LA & LV Dian	Cardiology & Research Cardiology & Research International Constitution (International Constitution (International Constitution) Antisz Dawie : Report Dawi : Visit No.: Performed By) - 2D Echocardiog	17-141-2019 11:19 27-34-2019 11:42 OPD/28-1007.09135480 DB-Bhow Champaneti Cardiology (G-2146) AMMANA MANA MANA Praphy Report
A La Recommende Car Electronic Car Electronic Car Alert Name ? Alert Nalert Name ? Alert Name ? Alert Name ?	U. N. Mehta Institute of C C Marken and CA & LMCA with etion; The discussion U. N. Mehta Institute of C C C C Marken by V Marken by V Ma	Cardiology & Research Cardiology & Research International Constitution (International Constitution (International Constitution) Antisz Dawie : Report Dawi : Visit No.: Performed By) - 2D Echocardiog	17-141-2019 11:19 27-34-2019 11:42 OPD/28-1007.09135480 DB-Bhow Champaneti Cardiology (G-2146) AMMANA MANA MANA Praphy Report
A La Recommende Car Electronic Car Electronic Car Alert Name ? Alert Nalert Name ? Alert Name ? Alert Name ?	ederate LV Oysfunction Inge anaurysm of RCA 5 LMCA wit etion: D. Anaurysm of RCA 5 LMCA 4 LMCA	Artic Dale 1 Network of the second s	17-141 2019 11:19 27-74-2019 15 42 OFD/08/907/08/2540 TOD/08/907/08/2540 Carlforgy (G-2340) WWWWWWWWWWWWWWWWWWWWWWWWWWWWWWWWWWWW
A La Recommend. Cat alient Name : alient No : goSex : alient No : goSex : alient No : goSex : alient No : goSex : alient Name : alient Son : goSex :	bederate LV Oysfunction Inge anaurysm of RCA & LMCA with etion; ID discussion U. N. Mehta Institute of C Control of the second of the se	Arica Dela Constantia del meta citago Annaldani materia anna del apartemation Materia anna del apartemation Arica Dela Il Report Dela Constantia Performa del Dela Constantia del Dela Constantia del Dela Constantia del Dela Constantia del Dela Constantia del Dela Constantia del Materia del Constantia del Dela Constantia del Materia del	17-343-2019 11:19 27-34-2019 11:49 27-34-2019 11:42 OPD/28-1007 (2012)5481 DAM Paradiate Cardiology (G-2246) AMMANA AMMANA Praphy Report X Teentory X Teentory
A La Recommende Car Electronic Car Electronic Car Alert Name ? Alert Nalert Name ? Alert Name ? Alert Name ?	bederate LV Oysfunction Inge anaurysm of RCA & LMCA with etion; ID discussion U. N. Mehta Institute of C Semilaria ton 1 M Control of the semilaria of t	Antis Davis Market City & Research Market City & Market City Market City & Market City Market City & Market City Market City Performed By - 2D Echocardiog mark. Bypoking (LAD & ICC 1018CA million & ACA 12mm of IMCA LMCA-4mm. Performed ID Davis	17-343-2019 11:19 27-34-2019 11:49 27-34-2019 11:42 OPD/28-1007 (2012)5481 DAM Paradiate Cardiology (G-2246) AMMANA AMMANA Praphy Report X Teentory X Teentory
A La Recommend. Cat alient Name : alient No : goSex : alient No : goSex : alient No : goSex : alient No : goSex : alient Name : alient Son : goSex :	bederate LV Oysfunction Inge anaurysm of RCA & LMCA with etion; ID discussion U. N. Mehta Institute of C Control of the second of the se	Antis Davis Market City & Research Market City & Market City Market City & Market City Market City & Market City Market City Performed By - 2D Echocardiog mark. Bypoking (LAD & ICC 1018CA million & ACA 12mm of IMCA LMCA-4mm. Performed ID Davis	17-343-2019 11:19 27-34-2019 11:49 27-34-2019 11:42 OPD/28-1007 (2012)5481 DAM Paradiate Cardiology (G-2246) AMMANA AMMANA Praphy Report X Teentory X Teentory

Patient was shifted to pediatric ward after 4 days then under good general condition discharged 3day after with indication of aspirin (3-5mg/kg) orally once a day.

DISSUSION

Coronary revascularization is indicated when myocardial ischemia due to significant coronary stenosis is present and causing chest pain or there is clinical evidence of ischemia on examination (9). In this patient angiogram detected aneurysm of RCA and left circumflex artery and LAD complete occulusion . and retrograde filling by collaterals via RCA .

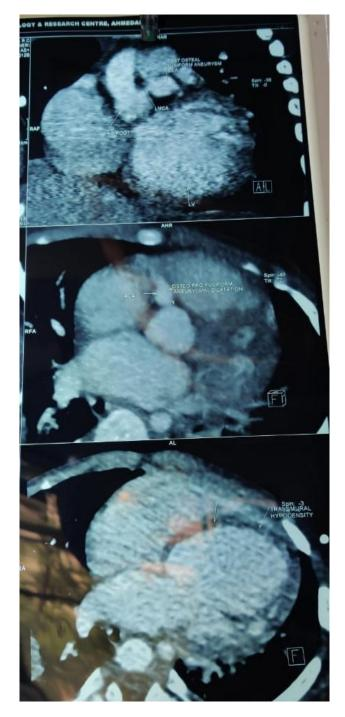

Its etiologic pathogen and associated immunological reactions have yet to beclarified. Immediately after commencement of the clinical symptoms fever and typical lesions of either the mucous membrane or the skin, dilatation of the coronary arteries can occur in approximately 10±20% of patients. In half of these patients, the aneurysms are regressing within 1 or 2 years, and no abnormalities are found by angiography in the coronary- arterial system. In the remaining, the aneurysms can persist with obviously irregular lumens of the coronary arteries. In 3% of the patients initially having aneurysms, coronary-arterial obstruction progresses. The time-span between the onset of the disease and development of the coronary-arterial stenosis leading to CABG varies from several months to 20 years. The indications for CABG are to be determined not only by ®ndings derived from angiography, but also on the basis of other clinical factors, such as severity of myocardial ischemia, history of myocardial infarction and ventricular performance, as have been discussed before (10-13).

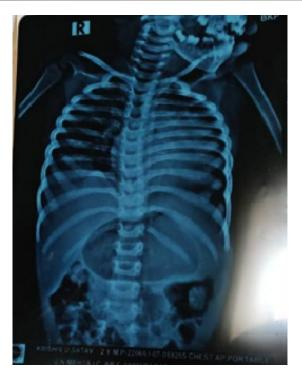

Successful CABG using SVG for this disease was first reported by Kitamura et al. in 1976 (14), and they also reported the efficacy of the use of ITA as a bypass graft in pediatric patients in 1985 (15). In our case, improvements in functional status in the intermediate term after such surgical procedures are undoubtedly encouraging. It should be noted, however, that the patency rate of SVG in the longer terms was less than ideal, particularly in small children. Presumably, degeneration of SVG progresses more frequently and more rapidly in small children. The growth in the patient's body size, furthermore, can be another factor of occlusion of the bypass graft. The arterial graft can grow (15), while SVG may not.

CONCLUSION

We report a case of kawasaki disease with aneurismal coronary artery. Patient is symptomatic due to low ejection fractionand recurrent pneumonia . CABG was indicated due to obstructed LAD and LIMA grafed to LAD which significantlyimproves flow across LAD and also improve ejection fraction in post op recovery area. It is one of several possible procedures to avoid the risk of future cardiac events in adulthood. Recommendation of such an intervention is a difficult decision with multiple considerations and individualization.

REFERENCES

1 Kawasaki T. 1967. Acute febrile mucocutaneous syndrome with lymphoid involvement with specific desquamation of the fingers and toes in children (in Japanese). *Jpn J Allergy.*, 16:178–222.

- 2 Kawasaki T, Kosaki I, Okawa S, Shigematsu I, Yanagawa H. 1974. A new infantile acute febrile mucocutaneous lymph node syndrome (MLNS) prevailing in Japan. Pediatrics; 54:271 – 276.
- 3 Newburger JW, Takahashi M, Burns JC. 1986. The treatment of Kawasaki syndrome with intravenous gamma-globulin. *N Engl J Med.*, 315:341 – 347.
- 4 Furusho K, Kamiya T, Nakano H. 1984. High-dose intravenous gammaglobulin for Kawasaki disease. Lancet 2:1055–1058.
- 5 Nash MC, Shah V, Dillon MJ. 1995. Soluble cell adhesion molecules and von Willebrand factor in children with Kawasaki disease. *Clin Exp Immunol.*, 101:13–17.
- 6 Kim DS, Lee KY. 1994. Serum soluble E-selection levels in Kawasaki disease. *Scand J Rheumatol.*, 23:283 286.
- 7 Abe J, Onimaru M, Matsumoto S, Noma S, Baba K, Ita Y. et al., 1997. Clinical role for a superantigen in Yersinia pseudotuberculosis infection. *J Clin Invest.*, 99:1823 1830.
- 8 Beiser AS, Takehashi M, Baker AL, Sundel RP, Newburger JW (US Multicenter Kawasaki Disease Study Group). A predictive instrument for coronary artery aneurysms in Kawasaki disease. Am J Cardiol 1998; 81:1116–1120.
- 9. Tsuda E. 2009. Coronary artery bypass grafting for coronary artery stenosis caused by Kawasaki disease. Expert Rev Cardiovasc Ther535–9.
- 10 Suzuki A, Kamiya T, Ono Y, Takahashi N, Naito Y, Kou Y. 1985. Indication of aortocoronary by-pass for coronary arterial obstruction due to Kawasaki disease. *Heart Vessels.*, 1:94-100.
- 11 Kato H, Kitamura S, Kawasaki T. 1987. Guidelines for treatment and management of cardiovascular sequelae in Kawasaki disease. *Heart Vessels.*, 3:50-54.
- 12 Kitamura S. 1993. Surgery for coronary artery disease and pediatric ischemic heart disease due to Kawasaki disease. *Asian Med J.*, 36:333-340.
- 13 Ino T, Shimazaki S, Nishimoto K, Iwahara M, Yabuta K. 1990. Indications for aortocoronary bypass surgery after Kawasaki disease. *J Pediatr.*, 117:1004-1006.
- 14 Kitamura S, Kawashima Y, Fujita T, Mori T, Oyama C. 1976. Aortocoronary bypass grafting in a child with coronary artery obstruction due to mucocutaneous lymphnode syndrome: report of a case. *Circulation.*, 53:1035±1040.
- 15 Kitamura S, Kawachi K, Oyama C, Miyagi Y, Morita R, Koh Y, Kim K, Nishii T. 1985. Severe Kawasaki heart disease treated with an internal mammary artery graft in pediatric patients. A ®rst successful report. *J Thorac Cardiovasc Surg.*, 89:860±866.
- 15 Kitamura S, Seki T, Kawachi K, Morita R, Kawata T, Mizuguchi K, Kobayashi S, Fukutomi M, Nishii T, Kobayashi H, Oyama C. 1988. Excellent patency and growth potential of internal mammary artery grafts in pediatric coronary artery bypass surgery. New evidence for a `live' conduit. *Circulation.*, 78:I129±I139.
