



International Journal of Current Research Vol. 6, Issue, 11, pp.9719-9720, November, 2014

#### **CASE STUDY**

## MESENTERIC TERATOMA IN A CHILD, A RARE CASE REPORT

\*Shreedhar S Khatavakar, Chandrakanthmadival and Rakesh, P.

Room no 210, Men's Hostel for PGs and Interns, Old Exhibition Building, Mysore Medical College, Irwin Road, Mysore, India

#### ARTICLE INFO

#### Article History:

Received 19<sup>th</sup> August, 2014 Received in revised form 04<sup>th</sup> September, 2014 Accepted 10<sup>th</sup> October, 2014 Published online 18<sup>th</sup> November, 2014

#### Key words:

Teratomas, Mediastinum Retroperitonium, Cranial cavity, Nasopharynx and Upper jaw.

#### **ABSTRACT**

Mesenteric teratomas are very rare tumors arising from totipotent primordial cells which displays a mixture of tissues of tridermal or bidermal origin. Teratomas are usually found in saccrococcygeal area (47.2%), in the gonads (31.6), and less frequently in other sites like neck, mediastinum, retroperitonium, cranial cavity, nasopharynx and upper jaw. Teratomas in GIT and associated organs like stomach and pancreas are very rare and there are only occasional case report on mesenteric teratoma.

Copyright © 2014 Shreedhar S Khatavakar et al. This is an open access article distributed under the Creative Commons Attribution License, which permits unrestricted use, distribution, and reproduction in any medium, provided the original work is properly cited.

### INTRODUCTION

A cystic mature teratoma develops from pleuripotent cells of embryologic remnants of the ectodermal lines and usually contains a combination of both cystic and solid elements including hair, teeth, cartilage, and dermal appendages. A plain x-ray abdomen shows teeth and bone. On CT, it shows characteristic sign called 'Rokitanskyprotruberence' (dermoid plug).

# Case report

A 7 year old male child presented with lump over the lower abdomen noticed 1 week back, which remained same size. Child doesn't have pain in the lump and also no gastro intestinal and genitourinary complaints. On examination, there was lump of size around 12\*8 cm in the hypogastric region. Borders are well made out. Lump is mobile in both vertical and horizontal direction. On leg raising lump becomes less prominent. On knee elbow position lump falls forward. All above examination findings suggest the lump is 12 \*8 cm in the hypogastric region. Borders are well made out. Lump is mobile in both vertical and horizontal direction. On leg raising, lump becomes less prominent. On knee elbow position lump falls forward. All above examination findings suggest the lump is intraperitoneal. On investigations, ultrasound abdomen showed heterogenous lesion with hyper echoic and mass of 11.5\*8.5 cm noted in the umbilical and hypogastric region.

CT abdomen showed large well defined heterogeneously enhancing hypodence predominantly solid mass lesion with intralesional fat componentin the lower abdomen s/o teratoma.

Child's abdomen was explored with mid midline incision. There was well circumscribed cystic mass of size about 12\*10 cm attached to mesentery of small bowel at jejunoileal junction. The mass contained haemorrhagic fluid with pultaceous material.

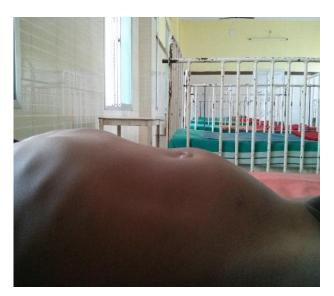

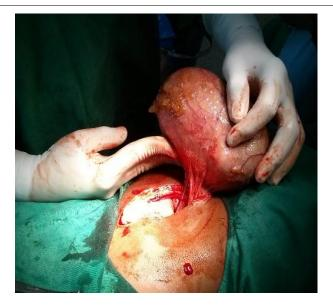

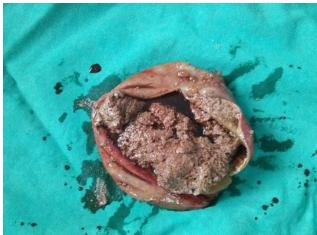

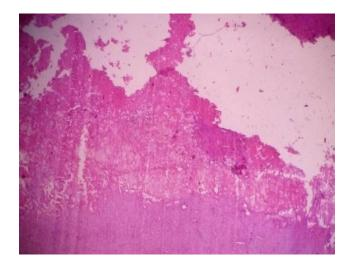

#### DISCUSSION

Teratomas have no pathognomonic signs or symptoms and their clinical manifestations depend greatly on size and location of growth. The anatomy of mesentery usually offers sufficient space considerable growth before symptoms can appear, particularly when lesion is located near root. The symptoms may develop early if the lesion is located at more periphery of mesentery. They presentfrequently as mass per abdomen, as in our case. Nausea, vomiting or constipation is the result of intestinal compression by mass. An intractable chronic diarrhoea as a manifestation has also been described (Upadhyaya *et al.*, 2010; Ratten *et al.*, 2007).

Plain abdominal radiograph commonly demonstrates soft tissue mass with calcification noted in nearly 60% of cases. USG shows in between predominantly cystic to predominantly solid mass with cysts. CT is considered as more suited for diagnosis. Complete surgical excision is the mainstay of treatment of intra-abdominal teratoma. Complete tumor resection is sufficient for benign teratoma. Most of the abdominal teratomas are benign in nature. The presence of immature elements in the histology needs chemotherapyand regular follow up. Serum AFP levels and USG abdomen are reliable methods of detecting recurrence.

#### REFERENCES

Cobel U, Calaminus G, Engert J, Kaatsch P, Gadner H, Bokkarink JP. 1998. Teratomas in infancy and childhood: *Med Paed. Oncology.*, 31; 8-15.

Mahvirsingh, KN. Ratan, Babita Rani, YS Kadian, 2013. Sonia hasija: infected mature teratoma of mesentery in a child. *AJCR*, 4(2): 18.

Ratten K N, Ratan SK, Jhanwar A, 2007. Immature mesenteric teratomacausing intestinal obstruction, *Indian journal of paediatrics*, 74; 207-8.

Tapper D, Lack EE, 1983. Teratomas in infancy and childhood. 54 year experience at the children's hospital medical centre. *Ann. Surg.*, 198:398-410.

Upadhyaya M, Rogers T, Thyagrajan MS. 2010. Infected mesenteric ileocaecaldermoid cyst in a child *JSCR*, 10:5.

\*\*\*\*\*